Chromosome Translocation t(10;19)(q26;q13) in a CIC-sarcoma

IOANNIS PANAGOPOULOS¹, KRISTIN ANDERSEN¹, LUDMILA GORUNOVA¹, HANNE REGINE HOGNESTAD², THOMAS DAHL PEDERSEN², INGVILD LOBMAIER², FRANCESCA MICCI¹ and SVERRE HEIM¹

> ¹Section for Cancer Cytogenetics, Institute for Cancer Genetics and Informatics, The Norwegian Radium Hospital, Oslo University Hospital, Oslo, Norway; ²Department of Pathology, Oslo University Hospital, Oslo, Norway

Abstract. Background/Aim: CIC-sarcomas are characterized by rearrangements of the capicua transcriptional repressor (CIC) gene on chromosome subband 19q13.2, generating chimeras in which CIC is the 5'-end partner. Most reported CICsarcomas have been detected using PCR amplifications together with Sanger sequencing, high throughput sequencing, and fluorescence in situ hybridization (FISH). Only a few CICrearranged tumors have been characterized cytogenetically. Here, we describe the cytogenetic and molecular genetic features of a CIC-sarcoma carrying a t(10;19)(q26;q13), a chromosomal rearrangement not previously detected in such neoplasms. Materials and Methods: A round cell sarcoma removed from the right thigh of a 57-year-old man was investigated by G-banding cytogenetics, FISH, PCR and Sanger sequencing. Results: The tumor cells had three cytogenetically related clones with the translocations t(9;18)(q22;q21) and t(10;19)(q26;q13) common to all of them. FISH with a BAC probe containing the CIC gene hybridized to the normal chromosome 19, to der(10)t(10;19), and to der(19)t(10;19). PCR using tumor cDNA as template together with Sanger sequencing detected two CIC::DUX4 fusion transcripts which both had a stop TAG codon immediately after the fusion point. Both transcripts are predicted to encode truncated CIC polypeptides lacking the carboxy terminal part of the native protein. This missing part is crucial for CIC's DNA

Correspondence to: Ioannis Panagopoulos, Section for Cancer Cytogenetics, Institute for Cancer Genetics and Informatics, The Norwegian Radium Hospital, Oslo University Hospital, Montebello, PO Box 4954 Nydalen, NO-0424 Oslo, Norway. Tel: +47 22782362, e-mail: ioannis.panagopoulos@rr-research.no

Key Words: CIC-sarcoma, chromosome translocation, t(10;19) (q26;q13), *CIC* rearrangement, *CIC::DUX4* fusion, truncated CIC protein, proline rich region.

This article is an open access article distributed under the terms and conditions of the Creative Commons Attribution (CC BY-NC-ND) 4.0 international license (https://creativecommons.org/licenses/by-nc-nd/4.0). binding capacity and interaction with other proteins. Conclusion: In addition to demonstrating that CIC rearrangement in sarcomas can occur via the microscopically visible translocation t(10;19)(q26;q13), the findings in the present case provide evidence that the missing part in CICtruncated proteins has important functions whose loss may be important in tumorigenesis.

According to the fifth edition of the World Health Organization classification of soft tissue and bone tumors, published in 2020, CIC-sarcoma is a high-grade, undifferentiated, round cell sarcoma characterized genomically by rearrangements of the capicua transcriptional repressor (CIC) gene on chromosome subband 19q13.2 with generation of fusions in which CIC is the 5'-end partner (1-4). The most common chimera, found in 95 % of the cases, stems from fusion of CIC with the double homeobox 4 gene (DUX4) (5, 6). Rare tumors have also been reported in which CIC fused with forkhead box O4 (FOXO4 on Xq13.1), leucine twenty homeobox (LEUTX on 19q13.2), NUT midline carcinoma family member 1 (NUTM1 on 15q14), and NUT family member 2A (NUTM2A on 10q23.2) (7-15). Recently, a fusion between ataxin 1 (ATXN1 on 6p22.3) and DUX4 was found in two central nervous system sarcomas (16, 17). Because the tumors with ATXN1::DUX4 had the same histology, immunohistochemical staining profile and DNA methylation pattern as CIC-rearranged sarcoma, it was concluded that the term 'CIC-rearranged sarcoma' may include some tumors with non-CIC alterations (16, 17).

The *DUX4* gene maps on the q35 band of chromosome 4 and is located within a D4Z4 repeat array associated with the autosomal dominant hereditary disease facioscapulohumeral muscular dystrophy (accession number AF117653) (18). A similar D4Z4 repeat array which also contains *DUX4* maps on chromosome band 10q26 (accession number AY028079) (19). *DUX4* is expressed and regulates genes during the early stages of embryogenesis (20-22). It is barely expressed in most adult tissues with the exception of testis and thymus (23, 24). In the testes, the *DUX4* genes from both 4q35 and 10q26 were in the germ-line lineage (23) shown to be expressed approximately

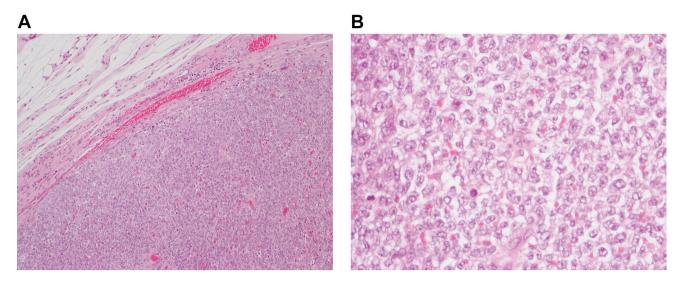

Figure 1. Microscopic examination of the CIC-sarcoma. (A) Hematoxylin and eosin (HE)-stained section showing the small round cell tumor, welldemarcated from the surrounding tissue, magnification $\times 100$. (B) HE-stained section showing the round cell morphology. Irregular vesicular nuclei, some with distinct nucleoli, magnification $\times 400$.

equally. *In vitro* expression experiments showed that DUX4 protein is localized to the nucleus, induces cell death, is a transcriptional activator of paired-like homeodomain transcription factor 1 (*PITX1*), and also functions as a corepressor of nuclear receptors of progesterone and glucocorticoids (25-27). In CIC-rearranged tumors, fusion of *CIC* with both 4q35/*DUX4* and 10q26/*DUX4* have been reported (5, 6, 28-38).

The majority of reported CIC-rearranged tumors were detected using various types of PCR amplifications together with Sanger sequencing, high throughput sequencing, and fluorescence *in situ* hybridization techniques (5, 6, 29-31, 33-35, 37-41). The detection of *CIC::DUX4* chimera has become crucial in establishing a correct diagnosis for tumors that are otherwise difficult to classify (42, 43).

Only very few CIC-rearranged tumors have been cytogenetically examined in spite of the fact that a chromosomal corollary to the gene fusion should be readily visible in suitably stained preparations intended for karyotyping. The translocation t(4;19)(q35;q13) was first described in 1992, as part of a complex karyotype, in an embryonal rhabdomyosarcoma (RMS) cell line (44) and as part of a three-way translocation, t(4;19;12)(q35;q13.1;q13), in a tumor diagnosed as undifferentiated/embryonal RMS (45). In 1996, t(4;19)(q35;q13) was found as a sole cytogenetic abnormality in a poorly differentiated extraskeletal mesenchymal sarcoma (46). That finding, together with the other two above-mentioned cases, led the authors to suggest that that t(4;19)(q35;q13) represents a recurrent chromosomal aberration typical of mesenchymal stem cells (46). It was subsequently found also in an

intrabdominal teratoma (47), a subcutaneous primitive neuroectodermal tumor/Ewing sarcoma without *EWSR1* rearrangements (48), and in two cases of Ewing-like sarcoma (5). Molecular investigation of the latter two tumors led to cloning and identification of the *CIC::DUX4* chimera (5). Later, a t(4;19)(q35;q13) was, in some cases together with a *CIC::DUX4* chimera, reported in seven more tumors diagnosed as undifferentiated round cell sarcomas (28, 31, 33, 36). A chromosome translocation t(4;22)(q35;q12), shown by FISH to fuse *EWSR1* with *DUX4*, was found in an embryonal rhabdomyosarcoma (49). Finally, a t(X;19) generating a *CIC::FOXO4* chimera was reported in both a desmoplastic small round cell tumor and an undifferentiated round cell sarcoma (8, 50).

Here, we update information about the genetics of CIC sarcomas and describe the genomic and pathological features of a diagnostically challenging tumor found to carry a t(10;19)(q26;q13) chromosome translocation leading to a *CIC::DUX4* chimera.

Materials and Methods

Ethics statement. The study was approved by the regional ethics committee (Regional komité for medisinsk forskningsetikk Sør-Øst, Norge, http://helseforskning.etikkom.no). Written informed consent was obtained from the patient to publication of the case details. The ethics committee's approval included a review of the consent procedure. All patient information has been de-identified.

Case report. The patient was a 57-year-old, previously healthy man who had experienced pain in his left inguinal region for one month. Radiological imaging showed a well demarcated tumour measuring

11.0×11.5×8.0 cm in the left adductor magnus muscle. The surgical specimen had a heterogeneous cut surface, brown and fleshy with areas of necrosis (<50% of tumour volume). Representative areas were selected for pathology analyses.

On microscopic examination (Figure 1), the tumour showed a small round cell neoplasm growing in sheets and lobules. The background was partly fibrotic, partly oedematous. The tumour cells had irregular vesicular chromatin, often with small nucleoli and a thin brim of light eosinophilic or clear cytoplasm. The mitotic rate was 23/10 HPF (1,734 mm²). Immunohistochemical staining was positive for CD99, TLE1, cylinD1, and BCOR (weak). MDM2, AE1/AE3, Cam5.2, and CD117 were focally positive. Myogenin, desmin, S100, CD34, TdT, CD3, CD20, MUM1, SOX10, Chromogranin A, and Synapthophysin were negative. Molecular analysis with the Oncomine childhood cancer panel (ThermoFisher Scientific, Waltham, MA, USA) showed no fusion transcripts.

Chromosome banding analysis. A representative tumor area was investigated cytogenetically as previously described (51). The material was mechanically and enzymatically disaggregated, and the resulting cells were short-term cultured, harvested and processed for cytogenetic examination. To obtain G-banding of chromosomes, Wright's stain was used (Sigma Aldrich; St Louis, MO, USA). The cytogenetic analysis and karyotype description followed the recommendations of the International System for Human Cytogenomic Nomenclature (ISCN) 2020 guidelines (52).

Fluorescence in situ hybridization (FISH). The BAC clone RP11-556K23, which maps to 19q13.2 and contains the *CIC* gene, was used (33). The FISH probe was prepared from bacteriophage Phi29 DNA polymerase amplified BAC DNAs using previously described methodology and labelled with fluorescein-12-dCTP (PerkinElmer, Boston, MA, USA) to obtain a green signal (53, 54). Fluorescent signals were captured and analyzed using the CytoVision system (Leica Biosystems, Newcastle, UK). BAC DNA was also sequenced with T7 (5'-TAATACGACTCACTATAGGG-3') and SP6 (5'-ATTTAGGTGACACTATAG-3') primers using the BigDye terminator v1.1 cycle sequencing kit (ThermoFisher Scientific) in order to obtain BAC-end sequences and verify the map position of BAC clone RP11-556K23.

Reverse transcription (RT) PCR and Sanger sequencing analyses. Total RNA was extracted using the miRNeasy Mini Kit (Qiagen, Hilden, Germany) from a frozen (-80°C) part of the tumor specimen adjacent to where material had been taken for cytogenetic analysis and histologic examination. cDNA was synthesized from one µg of total RNA in a 20 µl reaction volume using iScript Advanced cDNA Synthesis Kit for RT-qPCR according to the manufacturer's instructions (Bio-Rad, Hercules, CA, USA). cDNA corresponding to 20 ng total RNA was used as template in a 25 µl reaction volume PCR assay containing 12.5 µl Premix Ex Taq™ DNA Polymerase Hot Start Version (Takara Bio Europe/SAS, Saint-Germain-en-Laye, France) and 0.4 µM of each of the forward (CIC-4377F) and reverse (DUXL4-1553R1) primers. The sequence of the CIC-4377F primer was 5'-CCG AGG ACG TGC TTG GGG AGC TA-3' corresponding to position 4573-4595 of the NCBI Reference Sequence NM_015125.5 [Homo sapiens capicua transcriptional repressor (CIC), mRNA, reported 12-JUN-2022]. The sequence of the DUXL4-1553R1 primer was 5'-CCA GGA AAG AAT GGC AGT TCT CCG C-3' corresponding to position 1577-1553 of the reference sequence XM_047445716.1 (reported 05-April-2022) which represents a predicted *Homo sapiens* double homeobox protein 4-like protein 4 and maps on chromosome 10 (https://www.ncbi.nlm.nih.gov/nuccore/XM_047445716.1). The DUXL4-1553R1 primer corresponds also to position 1472-1448 (with a nucleotide substitution) of the reference sequence NM_001306068.3 (reported 24-July-2022) which represents the *Homo sapiens* double homeobox 4 (*DUX4*), transcript variant 1, mRNA and maps on 4q35.2.

PCR amplification was conducted on a C-1000 Thermal cycler (Bio-Rad) using the following thermal cycling profile: An initial denaturation step of 30 sec at 94°C followed by 35 cycles of 7 s at 98°C, 30 s at 60°C, 30 s at 72°C and a final extension step for 5 min at 72°C. Three μ l of the PCR products were stained with GelRed (Biotium, Fremont, CA, USA), analyzed by electrophoresis through 1.0% agarose gel, and photographed. DNA gel electrophoresis was performed using lithium borate buffer (55). The remaining PCR products were purified with the MinElute PCR Purification Kit (Qiagen) and cloned to pCR4-TOPO TA vector using the TOPO TA cloning kit for sequencing (ThermoFischer Scientific). Twelve colonies were sequenced with the dideoxy procedure using the BigDye terminator v1.1 cycle sequencing kit following the company's recommendations (ThermoFischer Scientific).

Bioinformatics. The sequences obtained by Sanger sequencing were compared to the NCBI Reference Sequences NM_015125.3 (*CIC*) and NM_001306068.3 (*DUX4*) using the Basic Local Alignment Search Tool (BLAST) (56). They were aligned to the sequences on the Human GRCh37/hg19 assembly and the recently described T2T-CHM13 v2.0 human genome (57) using the BLAST-like alignment tool (BLAT) and the human genome browser at UCSC (58, 59). They were also compared with the sequences reported in the articles by Italiano *et al.* (6), Machado *et al.* (32), Gambarotti *et al.* (34), Kao *et al.* (60), Tsukamoto *et al.* (37), Yoshida *et al.* (41), and Cocchi *et al.* (38). For multiple sequence alignment, the MultAlin software (61) was used (http://multalin.toulouse.inra.fr/multalin/).

Results

G-banding analysis of tumor cells detected three related clones which had the translocations t(9;18)(q22;q21) and t(10;19)(q26;q13) in common. The karyotype describing clonal evolution was: 46,XY,del(1)(p34p35),t(9;18)(q22;q21), t(10;19)(q26;q13)[5]/46,idem,-del(1),add(6)(p21), +r[3]/47,idem,-del(1),add(6),+8,+r[5]. A karyogram of the third clone is shown in Figure 2.

Sequencing of the BAC-probe RP11-556K23-end with the primer SP6 showed that this part of the clone corresponds to chr19:42,725,294-42,725,782 (GRCh37/hg19) (Figure 3A). Sequencing of the other end of the probe with the T7 primer showed it to correspond to chr19:42,941,280-42,941,801 (Figure 3B). The sequencing data verified that the BAC probe RP11-556K23 maps to subband 19q13.2 (Figure 3C) and contains many genes, among them *CIC* (Figure 3D). FISH with the BAC probe RP11-556K23 on metaphase spreads showed the probe hybridizing to three chromosomes resulting in green signals on the normal chromosome 19, on der(10)t(10;19), and on der(19)t(10;19) (Figures 3E and 3F).

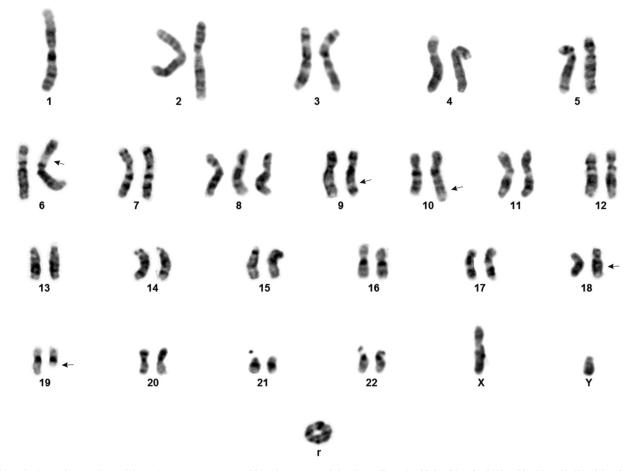

Figure 2. G-Banding analysis of the CIC-sarcoma represented by a karyogram of the clone 47, XY, -1, add(6)(p21), +8, t(9;18)(q22;q21), t(10;19)(q26;q13), +r. Arrows indicate breakpoints.

RT-PCR with primers CIC-4377F and DUXL4-1553R1 amplified an approximately 300 bp cDNA fragment (Figure 4A). Cloning to pCR4-TOPO TA vector and sequencing of the cloned amplified PCR product showed that it actually consisted of two chimeric CIC::DUX4 cDNA fragments. In the first fragment, named type 1 fusion, nucleotide 4750 of the CIC sequence with accession number NM_015125.5 fused to nucleotide 1418 of DUX4 sequence with accession number NM_001306068.3 (Figure 4B). In the second fragment, the type 2 CIC::DUX4 fusion transcript, nucleotide 4777 of the CIC/NM_015125.3 sequence had fused to nucleotide 1418 of DUX4/NM 001306068 (Figure 4C). At the junction, both transcripts had four nucleotides, AGGT, which were thus common to both CIC and DUX4 sequences (Figure 4B and C). Comparison of the type 1 and 2 CIC::DUX4 fusion transcripts with other published sequences showed that they are recurrent (Figure 5).

Because both *CIC::DUX4* cDNA fragments had a stop TAG codon immediately after the fusion point (Figure 4B

and C), they would code for a truncated CIC protein. Thus, *CIC::DUX4* fusion transcript type 1 would code for a truncated protein lacking the last 103 amino acids corresponding to amino acids 1506 to 1608 of the CIC protein with reference number NP_055940.3 (isoform CIC-S), whereas the type 2 *CIC::DUX4* transcript would code for a truncated protein that lacks the last 94 aa of CIC corresponding to amino acids 1515 to 1608 of the CIC protein/NP_055940.3 (isoform CIC-S) (Figure 6).

Discussion

In the present study, we used chromosome banding, FISH and RT-PCR/Sanger sequencing methodologies to reach the diagnosis CIC sarcoma for a tumor whose morphologic features alone were insufficient to arrive at this conclusion. Cytogenetic analysis showed, among several aberrations, a t(10;19)(q26;q13) chromosome translocation, while FISH showed splitting of a probe

Chr19:42,725,294-42,725,782

		C	nr19:42,7	25,294-42,	, 125, 162			
	Α	1	GAATTCACAG	TCTAATGGGG	AAGTTGGTCT	GGTAGAAATG	GACTGTGCAT	AGGGACAGTT
	~	61	AAACTCAGGG	TCGGCCAGGC	AGTGGCTTAC	ACCTCTAATT	CCAGCGCTTT	GGGAGGCCTG
	1	21	GGTGGGAGGA	TTGCTTGAGC	TCAGTAGTTC	GAGACCAGCC	TGGGCAACAT	AGGGAGACCT
	1	81	CTCTACAAAT	AATTTAAAAA	TTAGCCAGGG	GCTAGGTGTG	GTGGCTCACA	CCTGTAATCC
	2	41	CAGCACTTTG	GGAGACCATG	GTGGGTGGAT	TTCTTGAGGT	CAGGAGTTGA	AGACCAGCCT
	3	01	GGGCAACATG	ATGAAACCCC	ATCTCTACTA	ААААТАСААА	AATTATCCAG	GCGTGGTGGT
				AGTTCCAGCT				
				GCACTGAGCC				
			AAACTCTGTA					
	-							
		CI	hm10.120	41,280-42,	041 001			
	_					CCACACHCCC	CECCCA CA CC	
	В			CATGTACTCA				
				CTCTGCAAGG				
				GCCAAGTGAC				
				ATGTGGATAT				
				GTGGAAAGTA				
				AGGAAAAAAC				
				GATGTTTTGC				
				CATGCCTATA				GGATCACTTG
	4	81	AGGTTAAGAG	TTCAAGACCA	GCCTGACCAA	CATGGTAAAA	CC	
							cic	
С	19p13.3	3	19p13.2	p13.12 19p13.11 19	0p12	19q12 19q13.11 q13.1	2 19q13.2 13.31	q13.32 19q13.33 q13.41 q13.42 q13.43
-								
D		on c		e GRCh37/hg19:		mmminnn	aminmanan	10 000 000
_	Positi nr19:	on o	on human genom 42,750		chr19:42,700,560- 42,800,000	42,948,148 (247,5 42,850,	aminmanan	42,900,000
_			42,750		42,800,000	42,850,	aminmanan	
cl	nr19:	SeqS	42,750	,000	42,800,000 RP11	42,850, 1-556K23	000	SeqT7
cl	nr19: EDD24	Seq\$	42,750 	9,000 ⊪⊶ <u>C/C</u>	42,800,000 RP11	42,850, 1-556K23 ++++ TMEM145	000 CNFI	SeqT7
cl	nr19: EDD24	Seq5 (++ VF52	42,750 ≤≈≈ ₩ <i>ERF</i> • 26 ₩ ■	9,000 ⊪⊶ <u>C/C</u>	42,800,000 RP11	42,850, 1-556K23	000 CNFI	SeqT7
cl	nr19: EDD24	Seq5 (++ VF52	42,750 	9,000 ⊪⊶ <u>C/C</u>	42,800,000 RP11	42,850, 1-556K23 ++++ TMEM145	000 CNFI	SeqT7
ct DI	nr19: EDD24	Seq5 (++ VF52	42,750 ≤≈≈ ₩ <i>ERF</i> • 26 ₩ ■	9,000 ⊪⊶ <u>C/C</u>	42,800,000 RP11 HIMM AH1B3+++ PRR19+	42,850,1 1-556K23 ++++ TMEM145 GF81	000 CNFI	SeqT7
cl	nr19: EDD24	Seq5 (++ VF52	42,750 ≤≈≈ ₩ <i>ERF</i> • 26 ₩ ■	9,000 ⊪⊶ <u>C/C</u>	42,800,000 RP11 HIMM AH1B3+++ PRR19+	42,850, 1-556K23 ++++ TMEM145	000 CNFI	SeqT7
ct DI	nr19: EDD24	Seq5 (++ VF52	42,750 ≤≈≈ ₩ <i>ERF</i> • 26 ₩ ■	9,000 ⊪⊶ <u>C/C</u>	42,800,000 RP11 HIMM AH1B3+++ PRR19+	42,850,1 1-556K23 ++++ TMEM145 GF81	000 CNFI	SeqT7
ct DI	nr19: EDD24	Seq5 (++ VF52	42,750 ≤≈≈ ₩ <i>ERF</i> • 26 ₩ ■	9,000 ⊪⊶ <u>C/C</u>	42,800,000 RP11 HIMM AH1B3+++ PRR19+	42,850,1 1-556K23 ++++ TMEM145 GF81	000 CNFI	SeqT7
ct DI	nr19: EDD24	Seq5 (++ VF52	42,750 ≤≈≈ ₩ <i>ERF</i> • 26 ₩ ■	9,000 ⊪⊶ <u>C/C</u>	42,800,000 RP11 HIMM AH1B3+++ PRR19+	42,850,1 1-556K23 ++++ TMEM145 GF81	000 CNFI	SeqT7
ct DI	nr19: EDD24	Seq5 (++ VF52	42,750 ≤≈≈ ₩ <i>ERF</i> • 26 ₩ ■	9,000 ⊪⊶ <u>C/C</u>	42,800,000 RP11 HIMM AH1B3+++ PRR19+	42,850,1 1-556K23 ++++ TMEM145 GF81	000 CNFI	SeqT7
ct DI	nr19: EDD24	Seq5 (++ VF52	42,750 ≤≈≈ ₩ <i>ERF</i> • 26 ₩ ■	9,000 ⊪⊶ <u>C/C</u>	42,800,000 RP11 HIMM AH1B3+++ PRR19+	42,850,1 1-556K23 ++++ TMEM145 GF81	000 CNFI	SeqT7
ct DI	nr19: EDD24	Seq5 (++ VF52	42,750 ≤≈≈ ₩ <i>ERF</i> • 26 ₩ ■	9,000 ⊪⊶ <u>C/C</u>	42,800,000 RP11 HIMM AH1B3+++ PRR19+	42,850,1 1-556K23 ++++ TMEM145 GF81	000 CNFI	SeqT7
ct DI	nr19: EDD24	Seq5 (++ VF52	42,750 ≤≈≈ ₩ <i>ERF</i> • 26 ₩ ■	9,000 ⊪⊶ <u>C/C</u>	42,800,000 RP11 HIMM AH1B3+++ PRR19+	42,850,1 1-556K23 ++++ TMEM145 GF81	000 CNFI	SeqT7
ct DI	nr19: EDD24	Seq5 (++ VF52	42,750 ≤≈≈ ₩ <i>ERF</i> • 26 ₩ ■	9,000 ⊪⊶ <u>C/C</u>	42,800,000 RP11 HIMM AH1B3+++ PRR19+	42,850,1 1-556K23 ++++ TMEM145 GF81	000 CNFI	SeqT7
ct DI	nr19: EDD24	Seq5 (++ VF52	42,750 ≤≈≈ ₩ <i>ERF</i> • 26 ₩ ■	,000	42,800,000 RP11 HIMM AH1B3+++ PRR19+	42,850,1 1-556K23 ++++ TMEM145 GF81	000 CNFI	der(19)
ct DI	nr19: EDD24	Seq5 (++ VF52	42,750 ≤≈≈ ₩ <i>ERF</i> • 26 ₩ ■	9,000 ⊪⊶ <u>C/C</u>	42,800,000 RP11 HIMM AH1B3+++ PRR19+	42,850,1 1-556K23 ++++ TMEM145 GF81	000 CNFI	SeqT7
ct DI	nr19: EDD24	Seq5 (++ VF52	42,750 ≤≈≈ ₩ <i>ERF</i> • 26 ₩ ■	,000	42,800,000 RP11 HIMM AH1B3+++ PRR19+	42,850,1 1-556K23 ++++ TMEM145 GF81	000 CNFI	der(19)
ct DI	nr19: EDD24	Seq5 (++ VF52	42,750 ≤≈≈ ₩ <i>ERF</i> • 26 ₩ ■	,000	42,800,000 RP11 HIMM AH1B3+++ PRR19+	42,850,1 1-556K23 ++++ TMEM145 GF81	000 CNFI	der(19)
ct DI	nr19: EDD24	Seq5 (++ VF52	42,750 ≤≈≈ ₩ <i>ERF</i> • 26 ₩ ■	,000	42,800,000 RP11 HIMM AH1B3+++ PRR19+	42,850,1 1-556K23 ++++ TMEM145 GF81	000 CNFI	der(19)
ct DI	nr19: EDD24	Seq5 (++ VF52	42,750 ≤≈≈ ₩ <i>ERF</i> • 26 ₩ ■	,000	42,800,000 RP11 HIMM AH1B3+++ PRR19+	42,850,1 1-556K23 ++++ TMEM145 GF81	000 CNFI	der(19)
ct DI	nr19: EDD24	Seq5 (++ VF52	42,750 ≤≈≈ ₩ <i>ERF</i> • 26 ₩ ■	,000	42,800,000 RP11 HIMM AH1B3+++ PRR19+	42,850,1 1-556K23 ++++ TMEM145 GF81	000 CNFI	der(19)
ct DI	nr19: EDD24	Seq5 (++ VF52	42,750 ≤≈≈ ₩ <i>ERF</i> • 26 ₩ ■	,000	42,800,000 RP11 HIMM AH1B3+++ PRR19+	42,850,1 1-556K23 ++++ TMEM145 GF81	000 CNFI	der(19)
ct DI	nr19: EDD24	Seq5 (++ VF52	42,750 ≤≈≈ ₩ <i>ERF</i> • 26 ₩ ■	,000	42,800,000 RP11 HIMM AH1B3+++ PRR19+	42,850,1 1-556K23 ++++ TMEM145 GF81	000 CNFI	der(19)
ct DI	nr19: EDD24	Seq5 (++ VF52	42,750 ≤ ≤ ≤ 6 ↔ ■	,000	42,800,000 RP11 HIMM AH1B3+++ PRR19+	42,850,1 1-556K23 ++++ TMEM145 GF81	000 CNFI	der(19)

Figure 3. Fluorescence in situ hybridization (FISH) examination of the CIC-sarcoma. (A) Partial sequence of the BAC clone RP11-556K23 using the SP6 primer. (B) Partial sequence of the BAC clone RP11-556K23 using the T7 primer. (C) Ideogram of the chromosome 19 showing the mapping positions of the CIC gene (vertical line) and the BAC clone RP11-556K23 probe (green box). (D) Diagram showing the mapping pattern of the FISH probe RP11-556K23 for the CIC gene. Some neighboring genes in the region are also shown. (E) FISH results on a metaphase spread. Green signals are seen on chromosomes 19, der(10)t(10;19) and der(19)t(10;19). (F) Inverted DAPI staining of the metaphase spread used for FISH experiments.

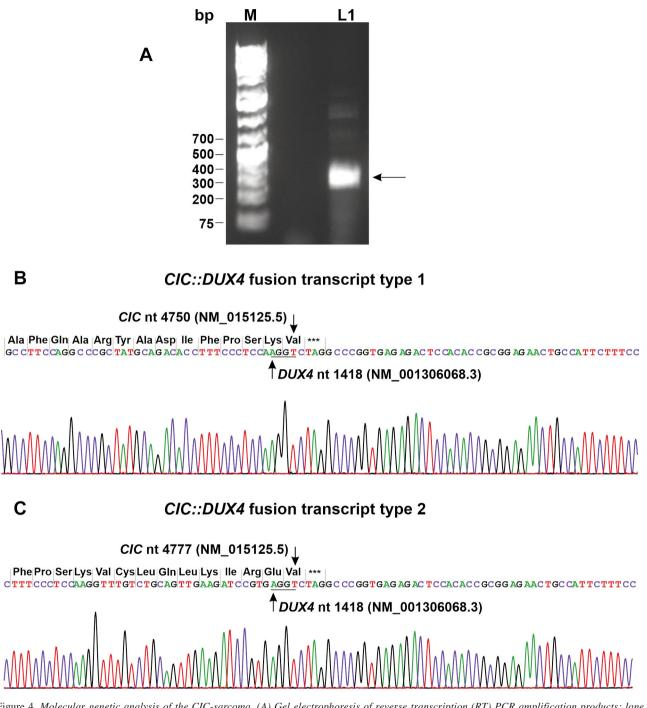

Figure 4. Molecular genetic analysis of the CIC-sarcoma. (A) Gel electrophoresis of reverse transcription (RT) PCR amplification products: lane 1, amplification of a 300 bp cDNA fragment using the forward primer CIC-4377F and the reverse primer DUXL4-1553R1. M, GeneRuler 1 kb Plus DNA ladder (ThermoFisher Scientific). (B) Partial sequence chromatogram showing the junction in the CIC::DUX4 fusion transcript type 1. (C) Partial sequence chromatogram showing the junction in the CIC::DUX4 fusion transcript type 2. The triplets and the corresponding coding amino acids are shown. Stop codon is noted with ***. The common four nucleotides AGGT at the junctions are underlined.

which contained the *CIC* gene and RT-PCR/Sanger sequencing confirmed the presence of a *CIC::DUX4* chimeric gene (Figure 2 and Figure 3).

To the best of our knowledge, this is the second solid tumor (of altogether four malignant neoplasms) in which a t(10;19)(q24;q13) translocation was detected. The

Present study, type 1		00000000000000			CT	R agaggggggg	
Cocchi et al., case 18					CT		
Gambarotti et al., case 18					CT		
Gambarotti et al., case 1 Gambarotti et al., case 2					CT		
Gambarotti et al., case 3					CT		
Gambarotti et al., case 3 Gambarotti et al., case 6					CT		
Gambarotti et al., case 6 Gambarotti et al., case 7					CT		
					CT		
Kao et al., case 6					CT		
Machado et al.							
Tsukamoto et al.					cc		
Yoshida et al., case 6a					C <u>T</u>		
Yoshida <i>et al.</i> , case 10					C <u>T</u>		
Yoshida <i>et al.</i> , case 13					C <u>T</u>		
Cocchi <i>et al.</i> , case 5					AGGTCT		
Cocchi et al., case 6	AGACATCTTT	CCCTCCAAGG			AGGTCT	AGGCCCGGTG	AGAGACT
Cocchi et al., case 7	AGACATCTTT	CCCTCCAAGG	TTTGTCTGCA	GTTGAAGATC	CCT	AGGCCCGGTG	AGAGACT
Cocchi et al., case 8	AGACATCTTT	CCCTCCAAGG	TTTGTCTGCA	GTTGAAGA	AGGTCT	AGGCCCGGTG	ATAG
Present study, type 2	AGACATCTTT	CCCTCCAAGG	TTTGTCTGCA	GTTGAAGATC	CGTGAGGTCT	AGGCCCGGTG	AGAGACT
Cocchi et al., case 1	AGACATCTTT	CCCTCCAAGG	TTTGTCTGCA	GTTGAAGATC	CGTGAGG-CT	AGGCCCGGTG	AGAGACT
Cocchi et al., case 2	AGACATCTTT	CCCTCCAAGG	TTTGTCTGCA	GTTGAAGATC	CGTGAGG-CT	AGGCCCGGTG	AGAGACT
Cocchi et al., case 3	AGACATCTTT	CCCTCCAAGG	TTTGTCTGCA	GTTGAAGATC	CGTGAGG-CT	AGGCCCGGTG	AGAGACT
Cocchi et al., case 4	AGACATCTTT	CCCTCCAAGG	TTTGTCTGCA	GTTGAAGATC	CGTGAGGTCT	AGGCCCGGTG	AGAGACT
Cocchi et al., case 13	AGACATCTTT	CCCTCCAAGG	TTTGTCTGCA	GTTGAAGATC	CGTGACGCCG	AGGCCCGGTG	AGAGACT
Cocchi et al., case 14	AGACATCTTT	CCCTCCAAGG	TTTGTCTGCA	GTTGAAGATC	CGTGAGGCCT	AGGCCCGGTG	AGAGACT
Cocchi et al., case 16	AGACATCTTT	CCCTCCAAGG	TTTGTCTGCA	GTTGAAGATC	CGTGAGGCCT	AGCCCGGTG	AGAGACT
Cocchi et al., case 17	AGACATCTTT	CCCTCCAAGG	TTTGTCTGCA	GTTGAAGATC	CGTGAGGCCT	AGGCCCGGTG	AGAGACT
Cocchi et al., case 19					CGTGAGG-CT		
Gambarotti et al., case 4	AGACATCTTT	CCCTCCAAGG	TTTGTCTGCA	GTTGAAGATC	CGTGAGGTCT	AGGCCCGGTG	AGAGACT
Gambarotti et al., case 5					CGTGAGGTCT		
Italiano et al., SBRCT9					CGTGAGGCCT		
Kao et al., case 7					CGTGAGGCCT		
Tsukamoto et al.					CGTGAGGTCC		
Yoshida et al., case 6b					CGTGAGGTCT		
Yoshida et al., case 10b					CGTGAGGTCT		
Yoshida et al., case 13b					CGTGAGGTCT		
CIC-NM 015125.5:4730-4789					CGTGAGGTGC		AGAGA01
DUX4 - NM 001306068.3:1414 - 144		CCCT COAROO	LIGICIOCA	OII OPPORTO			ACACACT
DUA4-NM 001300008.3:1414-144	0				TTCTAGGTCT	AGGCCCGGTG	AGAGACT

Figure 5. Multiple sequence alignment of the CIC::DUX4 fusion transcripts type 1 and type 2 with previously reported CIC::DUX4 fusion transcripts by Cocchi et al. (38), Gambarotti et al. (34), Kao et al. (60), Machado et al. (32), Tsukamoto et al. (37), Yoshida et al. (41) and Italiano et al. (6). CIC sequence is written in red and DUX4 sequence in black letters. The tetranucleotide AGGT which was found at the junction and was common to both CIC and DUX4 is written in blue letters. The stop codon TAG or TGA is underlined.

translocation was previously reported in two acute lymphoblastic leukemias as the sole cytogenetic abnormality (62, 63), and in a primary malignant neuroepithelial tumor of the kidney which had the karyotype 45,XX,derdic(1)t(1;13)(p1?3;p13),del(9)(p13),t(10;19)(q26;q13),-13 (64). At the DNA level, t(10;19)(q24;q13) has been shown to target different genes. It resulted in truncation of the *FAM53B* gene on subband 10q26.1 (63) in acute lymphoblastic leukemia, whereas in sarcomas it generates *CIC::DUX4* chimeric genes as shown by the present case and the tumors of references (6) and (37).

We detected two types, 1 and 2, of *CIC::DUX4* fusion transcript (Figure 4 and Figure 5), both of which were also reported in previous articles (Figure 5) (6, 32, 34, 37, 38, 41, 60). The common features of both transcripts are: 1) that the *CIC* gene breakpoint occurs in the coding region of the last exon (exon 20 in reference sequence NM_015125.5); 2) that the breakpoint in the *DUX4* gene occurs within the 3'-end untranslated region; 3) that at the junction there is a four

nucleotide sequence, AGGT, common to both *CIC* and *DUX4*, and 4) that a stop TGA codon is introduced after the fusion point resulting in a truncated CIC protein instead of the chimeric CIC::DUX4 protein.

The truncated protein encoded by *CIC::DUX4* fusion transcript 1 lacks the last 103 amino acids of the normal CIC protein (amino acid 1506-1608 in CIC/NP_055940.3), whereas the truncated protein coded for by *CIC::DUX4* fusion transcript 2 lacks the last 94 amino acids of the CIC protein (Figure 6A) (amino acids 1515-1608 in CIC/NP_055940.3). The N-terminal of the missing part contains the phylogenetically conserved peptide CLQLKIREVRQKIMQ (or RQKIMQ for the protein coded by *CIC::DUX4* fusion transcript 2) (Figure 6A and B) that is part of the C1 region of the CIC protein important for the repressor activity of CIC (65-67). Electrophoretic mobility shift assays with CIC protein from *Drosophila melanogaster* showed that deletion of the LKIREV or RQKL was enough for the CIC protein to lose its ability to bind at optimal CIC binding sites T(C/G)AATGAA (66, 67).

A CIC protein : NP_0055940.3

1506 CLQLKIREVR QKIMQAATPT EQPPGAEAPL PVPPPTGTAA APAPTPSPAG 1555 1556 GPDPTSPSSD SGTAQAAPPL PPPPESGPGQ PGWEGAPQP<mark>S</mark> PPPPGPSTAA 1605 1606 TGR

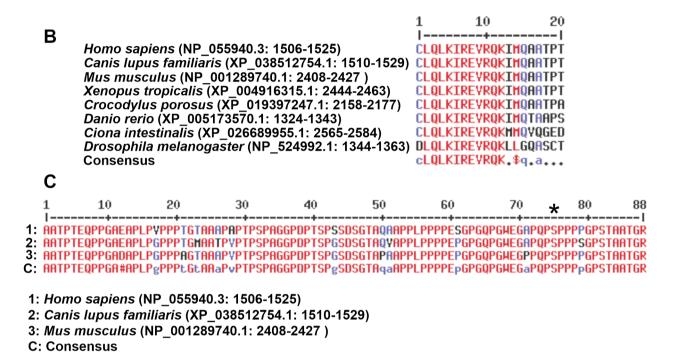

Figure 6. The C-terminal part of the CIC protein is absent from the truncated protein encoded by CIC::DUX4 fusion transcript 1. (A) The amino acid sequence of the missing part corresponds to amino acids 1506-1608 in CIC/NP_055940.3. The intrinsically disordered region containing 30 P (in bold) and 15 A amino acid residues is in gray background. The serine in the PSPP motif, which can be phosphorylated, is in red and underlined. (B). The phylogenetically conserved peptide CLQLKIREVRQKIMQ in various species. (C) Conservation of the intrinsically disordered region in mammals. *above serine in the PSPP motif.

The carboxyl-terminal part of the missing sequence (amino acids 1521-1608 in CIC/NP_055940.3) is conserved in placental mammals and is 34% rich in the hydrophobic amino acid proline (P) and 17% rich in alanine (A) (Figure 6A and C). Proline rich regions are found in intrinsically disordered regions of proteins and are involved in protein-protein interactions by binding SRC homology 3 (SH3), WW, GYF and EVH1 domains (68-76). Intrinsically disordered regions play important roles in a plethora of cellular functions (76-83). According to the database of protein disorder and mobility annotations (MobiDB), the missing part of the CIC protein (amino acids 1521-1608 in CIC/NP_055940.3) is an intrinsically disordered region (https://mobidb.org/Q96RK0) (84-86). It contains short motifs which may interact with the above-mentioned domains (Figure 6C). For example, LPVPP, APPLP and LPPPP may bind to the SH3 domain of a number of proteins (87, 88). The PPLP short motif may bind to Group

II WW domains, such as the WW domains of the amyloid beta precursor protein binding family B member 1 (APBB1, also known as FE65) and pre-mRNA processing factor 40 homolog A (PRPF40A, also known as FBP11) (89, 90). The motifs PPPP, LPPP and PSPP may bind to EVH1 domains from various proteins (69, 74). In addition, the serine (S) in PSPP (position 1595 in reference sequence NP_055940.3) can be phosphorylated (pS). Motif pSP was shown to bind to group IV WW domains, such as those from Pin1 (49), PDX-1 C-terminus-interacting factor, and NEDD4 proteins (91-93).

Proline rich regions are also found in repression domains of various transcription factors. The TP53 transcription factor has a 41.4% proline-rich and a 34.5% alanine-rich region between amino acids 64-92 in sequence with accession number NP_000537.3. This transcription repression domain is essential for the induction of apoptosis, for the activation of TP53 DNA binding capacity to tumor protein p53 inducible protein 3 (TP53I3, also known as PIG3), and for activation of TP53 following ionizing radiation (94-96). The HHEX (officially full name is haematopoietically expressed homeobox, also known as PRH) transcription factor has an N-terminal transcription repression domain between amino acids 1-143 in sequence with accession number NP_002720.1. It is 20% rich in proline and 11.4% rich in alanine (97-100). Finally, the transcription repression domain of the WT1 protein, found between amino acids 71-180 in sequence with accession number NP_000369.4, is 20%, 14%, and 13.6% rich in amino acids proline, glycine, and alanine, respectively (101-103).

Conclusion

Although functional studies are still lacking, current knowledge suggests that the missing part of CIC in the truncated proteins translated from *CIC::DUX4* fusion transcripts 1 and 2 influences the CIC protein's DNA binding capacity, the transcription repression function, and interaction with other proteins, possibly in particular interactions with proteins carrying an SH3, WW, GYF and EVH1 domain. Absence of this part of CIC seems to be crucial in CIC-mediated tumorigenesis.

Conflicts of Interest

The Authors declare that they have no potential conflicts of interest.

Authors' Contributions

IP designed and supervised the research, performed molecular genetic experiments and bioinformatics analysis, and wrote the manuscript. KA performed molecular genetic experiments and interpreted the data. LG performed cytogenetic analysis. HRH, TDP, and IL performed the pathological examination. FM evaluated the data. SH assisted with experimental design and writing of the manuscript. All Authors read and approved of the final manuscript.

Acknowledgements

This study was supported by grants from Radiumhospitalets Legater.

References

- 1 WHO Classification of Tumours Editorial Board: WHO classification of Tumours of Soft Tissue and Bone. Fifth edn. Lyon, France, International agency for research on cancer, 2020.
- 2 Anderson WJ and Doyle LA: Updates from the 2020 World Health Organization Classification of soft tissue and bone tumours. Histopathology 78(5): 644-657, 2021. PMID: 33438273. DOI: 10.1111/his.14265
- 3 Choi JH and Ro JY: The 2020 WHO Classification of tumors of bone: an updated review. Adv Anat Pathol 28(3): 119-138, 2021. PMID: 33480599. DOI: 10.1097/PAP.00000000000293

- 4 Kallen ME and Hornick JL: The 2020 WHO Classification: What's new in soft tissue tumor pathology? Am J Surg Pathol 45(1): e1-e23, 2021. PMID: 32796172. DOI: 10.1097/PAS. 000000000001552
- 5 Kawamura-Saito M, Yamazaki Y, Kaneko K, Kawaguchi N, Kanda H, Mukai H, Gotoh T, Motoi T, Fukayama M, Aburatani H, Takizawa T and Nakamura T: Fusion between *CIC* and *DUX4* up-regulates PEA3 family genes in Ewing-like sarcomas with t(4;19)(q35;q13) translocation. Hum Mol Genet 15(13): 2125-2137, 2006. PMID: 16717057. DOI: 10.1093/hmg/ddl136
- 6 Italiano A, Sung YS, Zhang L, Singer S, Maki RG, Coindre JM and Antonescu CR: High prevalence of *CIC* fusion with double-homeobox (*DUX4*) transcription factors in *EWSR1*negative undifferentiated small blue round cell sarcomas. Genes Chromosomes Cancer 51(3): 207-218, 2012. PMID: 22072439. DOI: 10.1002/gcc.20945
- 7 Brohl AS, Solomon DA, Chang W, Wang J, Song Y, Sindiri S, Patidar R, Hurd L, Chen L, Shern JF, Liao H, Wen X, Gerard J, Kim JS, Lopez Guerrero JA, Machado I, Wai DH, Picci P, Triche T, Horvai AE, Miettinen M, Wei JS, Catchpool D, Llombart-Bosch A, Waldman T and Khan J: The genomic landscape of the Ewing Sarcoma family of tumors reveals recurrent *STAG2* mutation. PLoS Genet *10*(7): e1004475, 2014. PMID: 25010205. DOI: 10.1371/journal.pgen.1004475
- 8 Sugita S, Arai Y, Tonooka A, Hama N, Totoki Y, Fujii T, Aoyama T, Asanuma H, Tsukahara T, Kaya M, Shibata T and Hasegawa T: A novel *CIC-FOXO4* gene fusion in undifferentiated small round cell sarcoma: a genetically distinct variant of Ewing-like sarcoma. Am J Surg Pathol *38(11)*: 1571-1576, 2014. PMID: 25007147. DOI: 10.1097/PAS.0000000000286
- 9 Huang SC, Zhang L, Sung YS, Chen CL, Kao YC, Agaram NP, Singer S, Tap WD, D'Angelo S and Antonescu CR: Recurrent *CIC* gene abnormalities in angiosarcomas: a molecular study of 120 cases with concurrent investigation of *PLCG1*, *KDR*, *MYC*, and *FLT4* gene alterations. Am J Surg Pathol 40(5): 645-655, 2016. PMID: 26735859. DOI: 10.1097/PAS.0000000 000000582
- 10 Hu W, Wang J, Yuan L, Zhang X, Ji Y, Song C, Zeng J and Sun X: Case report: a unique case of pediatric central nervous system embryonal tumor harboring the *CIC-LEUTX* fusion, germline *NBN* variant and somatic *TSC2* mutation: expanding the spectrum of *CIC*-rearranged neoplasia. Front Oncol 10: 598970, 2020. PMID: 33344249. DOI: 10.3389/fonc. 2020.598970
- 11 Mangray S, Kelly DR, LeGuellec S, Fridman E, Aggarwal S, Shago M, Matoso A, Madison R, Pramanik S, Zhong S, Li R, Lombardo KA, Cramer S, Pressey J, Ross JS, Corona RJ, Bratslavsky G, Argani P, Coindre JM, Somers GR, Ali SM and Yakirevich E: Clinicopathologic features of a series of primary renal *CIC*-rearranged sarcomas with comprehensive molecular analysis. Am J Surg Pathol *42(10)*: 1360-1369, 2018. PMID: 29901569. DOI: 10.1097/PAS.000000000001098
- 12 Schaefer IM, Dal Cin P, Landry LM, Fletcher CDM, Hanna GJ and French CA: *CIC-NUTM1* fusion: A case which expands the spectrum of *NUT*-rearranged epithelioid malignancies. Genes Chromosomes Cancer 57(9): 446-451, 2018. PMID: 29700887. DOI: 10.1002/gcc.3
- 13 Watson S, Perrin V, Guillemot D, Reynaud S, Coindre JM, Karanian M, Guinebretière JM, Freneaux P, Le Loarer F, Bouvet M, Galmiche-Rolland L, Larousserie F, Longchampt E,

Ranchere-Vince D, Pierron G, Delattre O and Tirode F: Transcriptomic definition of molecular subgroups of small round cell sarcomas. J Pathol 245(1): 29-40, 2018. PMID: 29431183. DOI: 10.1002/path.5053

- 14 Le Loarer F, Pissaloux D, Watson S, Godfraind C, Galmiche-Rolland L, Silva K, Mayeur L, Italiano A, Michot A, Pierron G, Vasiljevic A, Ranchère-Vince D, Coindre JM and Tirode F: Clinicopathologic features of *CIC-NUTM1* sarcomas, a new molecular variant of the family of *CIC*-fused sarcomas. Am J Surg Pathol 43(2): 268-276, 2019. PMID: 30407212. DOI: 10.1097/PAS.00000000001187
- 15 Mantilla JG, Ricciotti RW, Chen E, Hoch BL and Liu YJ: Detecting disease-defining gene fusions in unclassified round cell sarcomas using anchored multiplex PCR/targeted RNA next-generation sequencing-Molecular and clinicopathological characterization of 16 cases. Genes Chromosomes Cancer 58(10): 713-722, 2019. PMID: 31033080. DOI: 10.1002/ gcc.22763
- 16 Pratt D, Kumar-Sinha C, Cieślik M, Mehra R, Xiao H, Shao L, Franson A, Cantor E, Chinnaiyan AM, Mody R, Abdullaev Z, Aldape K, Quezado M and Camelo-Piragua S: A novel ATXNI-DUX4 fusion expands the spectrum of 'CIC-rearranged sarcoma' of the CNS to include non-CIC alterations. Acta Neuropathol 141(4): 619-622, 2021. PMID: 33550509. DOI: 10.1007/s00401-021-02278-3
- 17 Satomi K, Ohno M, Kubo T, Honda-Kitahara M, Matsushita Y, Ichimura K, Narita Y, Ichikawa H and Yoshida A: Central nervous system sarcoma with *ATXN1::DUX4* fusion expands the concept of *CIC*-rearranged sarcoma. Genes Chromosomes Cancer *61(11)*: 683-688, 2022. PMID: 35715887. DOI: 10.1002/gcc.23080
- 18 Gabriëls J, Beckers MC, Ding H, De Vriese A, Plaisance S, van der Maarel SM, Padberg GW, Frants RR, Hewitt JE, Collen D and Belayew A: Nucleotide sequence of the partially deleted D4Z4 locus in a patient with FSHD identifies a putative gene within each 3.3 kb element. Gene 236(1): 25-32, 1999. PMID: 10433963. DOI: 10.1016/s0378-1119(99)00267-x
- 19 van Geel M, Dickson MC, Beck AF, Bolland DJ, Frants RR, van der Maarel SM, de Jong PJ and Hewitt JE: Genomic analysis of human chromosome 10q and 4q telomeres suggests a common origin. Genomics 79(2): 210-217, 2002. PMID: 11829491. DOI: 10.1006/geno.2002.6690
- 20 Hendrickson PG, Doráis JA, Grow EJ, Whiddon JL, Lim JW, Wike CL, Weaver BD, Pflueger C, Emery BR, Wilcox AL, Nix DA, Peterson CM, Tapscott SJ, Carrell DT and Cairns BR: Conserved roles of mouse DUX and human DUX4 in activating cleavage-stage genes and MERVL/HERVL retrotransposons. Nat Genet 49(6): 925-934, 2017. PMID: 28459457. DOI: 10.1038/ng.3844
- 21 Whiddon JL, Langford AT, Wong CJ, Zhong JW and Tapscott SJ: Conservation and innovation in the DUX4-family gene network. Nat Genet 49(6): 935-940, 2017. PMID: 28459454. DOI: 10.1038/ng.3846
- 22 Mocciaro E, Runfola V, Ghezzi P, Pannese M and Gabellini D: DUX4 role in normal physiology and in FSHD muscular dystrophy. Cells *10(12)*: 3322, 2021. PMID: 34943834. DOI: 10.3390/cells10123322
- 23 Snider L, Geng LN, Lemmers RJ, Kyba M, Ware CB, Nelson AM, Tawil R, Filippova GN, van der Maarel SM, Tapscott SJ and Miller DG: Facioscapulohumeral dystrophy: incomplete

suppression of a retrotransposed gene. PLoS Genet *6(10)*: e1001181, 2010. PMID: 21060811. DOI: 10.1371/journal. pgen.1001181

- 24 Das S and Chadwick BP: Influence of repressive histone and DNA methylation upon D4Z4 transcription in non-myogenic cells. PLoS One *11(7)*: e0160022, 2016. PMID: 27467759. DOI: 10.1371/journal.pone.0160022
- 25 Dixit M, Ansseau E, Tassin A, Winokur S, Shi R, Qian H, Sauvage S, Mattéotti C, van Acker AM, Leo O, Figlewicz D, Barro M, Laoudj-Chenivesse D, Belayew A, Coppée F and Chen YW: *DUX4*, a candidate gene of facioscapulohumeral muscular dystrophy, encodes a transcriptional activator of PITX1. Proc Natl Acad Sci U S A *104*(46): 18157-18162, 2007. PMID: 17984056. DOI: 10.1073/pnas.0708659104
- 26 Kowaljow V, Marcowycz A, Ansseau E, Conde CB, Sauvage S, Mattéotti C, Arias C, Corona ED, Nuñez NG, Leo O, Wattiez R, Figlewicz D, Laoudj-Chenivesse D, Belayew A, Coppée F and Rosa AL: The *DUX4* gene at the FSHD1A locus encodes a pro-apoptotic protein. Neuromuscul Disord *17*(8): 611-623, 2007. PMID: 17588759. DOI: 10.1016/j.nmd.2007.04.002
- 27 Quintero J, Saad NY, Pagnoni SM, Jacquelin DK, Gatica LV, Harper SQ and Rosa AL: The DUX4 protein is a co-repressor of the progesterone and glucocorticoid nuclear receptors. FEBS Lett 596(20): 2644-2658, 2022. PMID: 35662006. DOI: 10.1002/1873-3468.14416
- 28 Rakheja D, Goldman S, Wilson KS, Lenarsky C, Weinthal J and Schultz RA: Translocation (4;19)(q35;q13.1)-associated primitive round cell sarcoma: report of a case and review of the literature. Pediatr Dev Pathol *11*(3): 239-244, 2008. PMID: 17990934. DOI: 10.2350/07-06-0296.1
- 29 Yoshimoto M, Graham C, Chilton-MacNeill S, Lee E, Shago M, Squire J, Zielenska M and Somers GR: Detailed cytogenetic and array analysis of pediatric primitive sarcomas reveals a recurrent *CIC-DUX4* fusion gene event. Cancer Genet Cytogenet 195(1): 1-11, 2009. PMID: 19837261. DOI: 10.1016/j.cancergencyto.2009.06.015
- 30 Graham C, Chilton-MacNeill S, Zielenska M and Somers GR: The *CIC-DUX4* fusion transcript is present in a subgroup of pediatric primitive round cell sarcomas. Hum Pathol 43(2): 180-189, 2012. PMID: 21813156. DOI: 10.1016/j.humpath.2011.04.023
- 31 Choi EY, Thomas DG, McHugh JB, Patel RM, Roulston D, Schuetze SM, Chugh R, Biermann JS and Lucas DR: Undifferentiated small round cell sarcoma with t(4;19)(q35;q13.1) *CIC-DUX4* fusion: a novel highly aggressive soft tissue tumor with distinctive histopathology. Am J Surg Pathol 37(9): 1379-1386, 2013. PMID: 23887164. DOI: 10.1097/PAS.0b013e318297a57d
- 32 Machado I, Cruz J, Lavernia J, Rubio L, Campos J, Barrios M, Grison C, Chene V, Pierron G, Delattre O and Llombart-Bosch A: Superficial EWSR1-negative undifferentiated small round cell sarcoma with CIC/DUX4 gene fusion: a new variant of Ewing-like tumors with locoregional lymph node metastasis. Virchows Arch 463(6): 837-842, 2013. PMID: 24213312. DOI: 10.1007/s00428-013-1499-9
- 33 Panagopoulos I, Gorunova L, Bjerkehagen B and Heim S: The "grep" command but not FusionMap, FusionFinder or ChimeraScan captures the *CIC-DUX4* fusion gene from whole transcriptome sequencing data on a small round cell tumor with t(4;19)(q35;q13). PLoS One 9(6): e99439, 2014. PMID: 24950227. DOI: 10.1371/journal.pone.0099439

- 34 Gambarotti M, Benini S, Gamberi G, Cocchi S, Palmerini E, Sbaraglia M, Donati D, Picci P, Vanel D, Ferrari S, Righi A and Dei Tos AP: *CIC-DUX4* fusion-positive round-cell sarcomas of soft tissue and bone: a single-institution morphological and molecular analysis of seven cases. Histopathology 69(4): 624-634, 2016. PMID: 27079694. DOI: 10.1111/his.12985
- 35 Antonescu CR, Owosho AA, Zhang L, Chen S, Deniz K, Huryn JM, Kao YC, Huang SC, Singer S, Tap W, Schaefer IM and Fletcher CD: Sarcomas with *CIC*-rearrangements are a distinct pathologic entity with aggressive outcome: a clinicopathologic and molecular study of 115 cases. Am J Surg Pathol *41*(7): 941-949, 2017. PMID: 28346326. DOI: 10.1097/PAS. 00000000000846
- 36 Krskova L, Stejskalova E, Kabickova E, Mrhalova M and Kodet R: A t(4;19) pediatric undifferentiated sarcoma with a novel variant of the *CIC-DUX4* fusion transcript. Pathol Res Pract 213(3): 281-285, 2017. PMID: 28062084. DOI: 10.1016/j.prp.2016.12.005
- 37 Tsukamoto Y, Futani H, Yoshiya S, Watanabe T, Kihara T, Matsuo S and Hirota S: Primary undifferentiated small round cell sarcoma of the deep abdominal wall with a novel variant of t(10;19) *CIC-DUX4* gene fusion. Pathol Res Pract 213(10): 1315-1321, 2017. PMID: 28645808. DOI: 10.1016/j.prp.2017. 06.008
- 38 Cocchi S, Gamberi G, Magagnoli G, Maioli M, Righi A, Frisoni T, Gambarotti M and Benini S: *CIC* rearranged sarcomas: A single institution experience of the potential pitfalls in interpreting *CIC* FISH results. Pathol Res Pract 231: 153773, 2022. PMID: 35093696. DOI: 10.1016/j.prp. 2022.153773
- 39 Kajtár B, Tornóczky T, Kálmán E, Kuzsner J, Hogendoorn PC and Szuhai K: CD99-positive undifferentiated round cell sarcoma diagnosed on fine needle aspiration cytology, later found to harbour a *CIC-DUX4* translocation: a recently described entity. Cytopathology 25(2): 129-132, 2014. PMID: 23834194. DOI: 10.1111/cyt.12079
- 40 Loke BN, Lee VKM, Sudhanshi J, Wong MK, Kuick CH, Puhaindran M and Chang KTE: Novel exon-exon breakpoint in *CIC-DUX4* fusion sarcoma identified by anchored multiplex PCR (Archer FusionPlex Sarcoma Panel). J Clin Pathol 70(8): 697-701, 2017. PMID: 28137728. DOI: 10.1136/jclinpath-2016-204247
- 41 Yoshida A, Arai Y, Kobayashi E, Yonemori K, Ogura K, Hama N, Mukai W, Motoi T, Kawai A, Shibata T and Hiraoka N: *CIC* break-apart fluorescence in-situ hybridization misses a subset of *CIC-DUX4* sarcomas: a clinicopathological and molecular study. Histopathology 71(3): 461-469, 2017. PMID: 28493604. DOI: 10.1111/his.13252
- 42 Donthi D, Malik P, Prenshaw KL and Hong H: A rare case of round cell sarcoma with *CIC-DUX4* mutation mimicking a phlegmon: review of literature. Am J Case Rep 21: e925683, 2020. PMID: 32873768. DOI: 10.12659/AJCR.925683
- 43 Aranza S, Roydhouse C and Kho J: A rare diagnostically challenging case of *CIC-DUX4* sarcoma arising in the neck. Pathology, 2022. PMID: 35691724. DOI: 10.1016/j.pathol. 2022.03.010
- 44 Urumov IJ and Manolova Y: Cytogenetic analysis of an embryonal rhabdomyosarcoma cell line. Cancer Genet Cytogenet 61(2): 214-215, 1992. PMID: 1322234. DOI: 10.1016/0165-4608(92)90092-m

- 45 Roberts P, Browne CF, Lewis IJ, Bailey CC, Spicer RD, Williams J and Batcup G: 12q13 abnormality in rhabdomyosarcoma. A nonrandom occurrence? Cancer Genet Cytogenet 60(2): 135-140, 1992. PMID: 1606556. DOI: 10.1016/0165-4608(92)90005-s
- 46 Richkind KE, Romansky SG and Finklestein JZ: t(4;19)(q35;q13.1): a recurrent change in primitive mesenchymal tumors? Cancer Genet Cytogenet 87(1): 71-74, 1996. PMID: 8646746. DOI: 10.1016/0165-4608(95)00240-5
- 47 Bussey KJ, Lawce HJ, Olson SB, Arthur DC, Kalousek DK, Krailo M, Giller R, Heifetz S, Womer R and Magenis RE: Chromosome abnormalities of eighty-one pediatric germ cell tumors: sex-, age-, site-, and histopathology-related differences—a Children's Cancer Group study. Genes Chromosomes Cancer 25(2): 134-146, 1999. PMID: 10337997.
- 48 Somers GR, Shago M, Zielenska M, Chan HS and Ngan BY: Primary subcutaneous primitive neuroectodermal tumor with aggressive behavior and an unusual karyotype: case report. Pediatr Dev Pathol 7(5): 538-545, 2004. PMID: 15547779. DOI: 10.1007/s10024-004-2024-6
- 49 Sirvent N, Trassard M, Ebran N, Attias R and Pedeutour F: Fusion of *EWSR1* with the *DUX4* facioscapulohumeral muscular dystrophy region resulting from t(4;22)(q35;q12) in a case of embryonal rhabdomyosarcoma. Cancer Genet Cytogenet 195(1): 12-18, 2009. PMID: 19837262. DOI: 10.1016/j.cancergencyto.2009.06.011
- 50 Yustein JT, Rednam S, Bertuch AA, Goss JA, Brandt ML, Eldin K, Lu X and Hicks J: Abdominal undifferentiated small round cell tumor with unique translocation (X;19)(q13;q13.3). Pediatr Blood Cancer 54(7): 1041-1044, 2010. PMID: 20162687. DOI: 10.1002/pbc.22437
- 51 Panagopoulos I, Gorunova L, Lund-Iversen M, Andersen K, Andersen HK, Lobmaier I, Bjerkehagen B and Heim S: Cytogenetics of spindle cell/pleomorphic lipomas: Karyotyping and FISH analysis of 31 tumors. Cancer Genomics Proteomics 15(3): 193-200, 2018. PMID: 29695401. DOI: 10.21873/cgp. 20077
- 52 McGowan-Jordan J, Hastings RJ and Moore S: ISCN 2020: An International system for human cytogenomic nomenclature. Basel, Karger, pp. 164, 2020.
- 53 Roohi J, Cammer M, Montagna C and Hatchwell E: An improved method for generating BAC DNA suitable for FISH. Cytogenet Genome Res 121(1): 7-9, 2008. PMID: 18544919. DOI: 10.1159/000124374
- 54 Panagopoulos I, Gorunova L, Andersen K, Lund-Iversen M, Hognestad HR, Lobmaier I, Micci F and Heim S: Chromosomal translocation t(5;12)(p13;q14) leading to fusion of high-mobility group AT-hook 2 gene with intergenic sequences from chromosome sub-band 5p13.2 in benign myoid neoplasms of the breast: a second case. Cancer Genomics Proteomics 19(4): 445-455, 2022. PMID: 35732319. DOI: 10.21873/cgp.20331
- 55 Singhal H, Ren YR and Kern SE: Improved DNA electrophoresis in conditions favoring polyborates and lewis acid complexation. PLoS One *5*(*6*): e11318, 2010. PMID: 20593002. DOI: 10.1371/journal.pone.0011318
- 56 Altschul SF, Gish W, Miller W, Myers EW and Lipman DJ: Basic local alignment search tool. J Mol Biol 215(3): 403-410, 1990. PMID: 2231712. DOI: 10.1016/S0022-2836(05)80360-2
- 57 Nurk S, Koren S, Rhie A, Rautiainen M, Bzikadze AV, Mikheenko A, Vollger MR, Altemose N, Uralsky L, Gershman

A, Aganezov S, Hoyt SJ, Diekhans M, Logsdon GA, Alonge M, Antonarakis SE, Borchers M, Bouffard GG, Brooks SY, Caldas GV, Chen NC, Cheng H, Chin CS, Chow W, de Lima LG, Dishuck PC, Durbin R, Dvorkina T, Fiddes IT, Formenti G, Fulton RS, Fungtammasan A, Garrison E, Grady PGS, Graves-Lindsay TA, Hall IM, Hansen NF, Hartley GA, Haukness M, Howe K, Hunkapiller MW, Jain C, Jain M, Jarvis ED, Kerpedjiev P, Kirsche M, Kolmogorov M, Korlach J, Kremitzki M, Li H, Maduro VV, Marschall T, McCartney AM, McDaniel J, Miller DE, Mullikin JC, Myers EW, Olson ND, Paten B, Peluso P, Pevzner PA, Porubsky D, Potapova T, Rogaev EI, Rosenfeld JA, Salzberg SL, Schneider VA, Sedlazeck FJ, Shafin K, Shew CJ, Shumate A, Sims Y, Smit AFA, Soto DC, Sović I, Storer JM, Streets A, Sullivan BA, Thibaud-Nissen F, Torrance J, Wagner J, Walenz BP, Wenger A, Wood JMD, Xiao C, Yan SM, Young AC, Zarate S, Surti U, McCoy RC, Dennis MY, Alexandrov IA, Gerton JL, O'Neill RJ, Timp W, Zook JM, Schatz MC, Eichler EE, Miga KH and Phillippy AM: The complete sequence of a human genome. Science 376(6588): 44-53, 2022. PMID: 35357919. DOI: 10.1126/science.abj6987

- 58 Kent WJ: BLAT—the BLAST-like alignment tool. Genome Res 12(4): 656-664, 2002. PMID: 11932250. DOI: 10.1101/gr.229202
- 59 Kent WJ, Sugnet CW, Furey TS, Roskin KM, Pringle TH, Zahler AM and Haussler D: The human genome browser at UCSC. Genome Res 12(6): 996-1006, 2002. PMID: 12045153. DOI: 10.1101/gr.229102
- 60 Kao YC, Sung YS, Chen CL, Zhang L, Dickson BC, Swanson D, Vaiyapuri S, Latif F, Alholle A, Huang SC, Hornick JL and Antonescu CR: ETV transcriptional upregulation is more reliable than RNA sequencing algorithms and FISH in diagnosing round cell sarcomas with CIC gene rearrangements. Genes Chromosomes Cancer 56(6): 501-510, 2017. PMID: 28233365. DOI: 10.1002/gcc.22454
- 61 Corpet F: Multiple sequence alignment with hierarchical clustering. Nucleic Acids Res 16(22): 10881-10890, 1988. PMID: 2849754. DOI: 10.1093/nar/16.22.10881
- 62 De Braekeleer M, Poon MC, Russell J and Lin CC: A case of acute lymphoblastic leukemia with t(10;19)(q26;q13). Cancer Genet Cytogenet 16(4): 369-372, 1985. PMID: 3856474. DOI: 10.1016/0165-4608(85)90247-x
- 63 Panagopoulos I, Gorunova L, Torkildsen S, Tierens A, Heim S and Micci F: *FAM53B* truncation caused by t(10;19)(q26;q13) chromosome translocation in acute lymphoblastic leukemia. Oncol Lett *13*(4): 2216-2220, 2017. PMID: 28454383. DOI: 10.3892/ol.2017.5705
- 64 Parham DM, Roloson GJ, Feely M, Green DM, Bridge JA and Beckwith JB: Primary malignant neuroepithelial tumors of the kidney: a clinicopathologic analysis of 146 adult and pediatric cases from the National Wilms' Tumor Study Group Pathology Center. Am J Surg Pathol 25(2): 133-146, 2001. PMID: 11176062. DOI: 10.1097/00000478-200102000-00001
- 65 Astigarraga S, Grossman R, Díaz-Delfín J, Caelles C, Paroush Z and Jiménez G: A MAPK docking site is critical for downregulation of Capicua by Torso and EGFR RTK signaling. EMBO J 26(3): 668-677, 2007. PMID: 17255944. DOI: 10.1038/sj.emboj.7601532
- 66 Forés M, Simón-Carrasco L, Ajuria L, Samper N, González-Crespo S, Drosten M, Barbacid M and Jiménez G: A new mode of DNA binding distinguishes Capicua from other HMG-box factors and explains its mutation patterns in cancer. PLoS Genet

13(3): e1006622, 2017. PMID: 28278156. DOI: 10.1371/ journal.pgen.1006622

- 67 Papagianni A, Forés M, Shao W, He S, Koenecke N, Andreu MJ, Samper N, Paroush Z, González-Crespo S, Zeitlinger J and Jiménez G: Capicua controls Toll/IL-1 signaling targets independently of RTK regulation. Proc Natl Acad Sci U.S.A. *115(8)*: 1807-1812, 2018. PMID: 29432195. DOI: 10.1073/pnas.1713930115
- 68 Kay BK, Williamson MP and Sudol M: The importance of being proline: the interaction of proline-rich motifs in signaling proteins with their cognate domains. FASEB J 14(2): 231-241, 2000. PMID: 10657980.
- 69 Renfranz PJ and Beckerle MC: Doing (F/L)PPPPs: EVH1 domains and their proline-rich partners in cell polarity and migration. Curr Opin Cell Biol *14(1)*: 88-103, 2002. PMID: 11792550. DOI: 10.1016/s0955-0674(01)00299-x
- 70 Ball LJ, Kühne R, Schneider-Mergener J and Oschkinat H: Recognition of proline-rich motifs by protein-proteininteraction domains. Angew Chem Int Ed Engl 44(19): 2852-2869, 2005. PMID: 15880548. DOI: 10.1002/anie.200400618
- Kofler MM and Freund C: The GYF domain. FEBS J 273(2): 245-256, 2006. PMID: 16403013. DOI: 10.1111/j.1742-4658.2005.05078.x
- 72 Freund C, Schmalz HG, Sticht J and Kühne R: Proline-rich sequence recognition domains (PRD): ligands, function and inhibition. Handb Exp Pharmacol (*186*): 407-429, 2008. PMID: 18491062. DOI: 10.1007/978-3-540-72843-6_17
- 73 Kofler M, Schuemann M, Merz C, Kosslick D, Schlundt A, Tannert A, Schaefer M, Lührmann R, Krause E and Freund C: Proline-rich sequence recognition: I. Marking GYF and WW domain assembly sites in early spliceosomal complexes. Mol Cell Proteomics 8(11): 2461-2473, 2009. PMID: 19483244. DOI: 10.1074/mcp.M900191-MCP200
- 74 Peterson FC and Volkman BF: Diversity of polyproline recognition by EVH1 domains. Front Biosci (Landmark Ed) 14(3): 833-846, 2009. PMID: 19273103. DOI: 10.2741/3281
- 75 Morgan AA and Rubenstein E: Proline: the distribution, frequency, positioning, and common functional roles of proline and polyproline sequences in the human proteome. PLoS One 8(1): e53785, 2013. PMID: 23372670. DOI: 10.1371/journal. pone.0053785
- 76 Theillet FX, Kalmar L, Tompa P, Han KH, Selenko P, Dunker AK, Daughdrill GW and Uversky VN: The alphabet of intrinsic disorder: I. Act like a Pro: On the abundance and roles of proline residues in intrinsically disordered proteins. Intrinsically Disord Proteins 1(1): e24360, 2013. PMID: 28516008. DOI: 10.4161/idp.24360
- Dunker AK, Cortese MS, Romero P, Iakoucheva LM and Uversky VN: Flexible nets. The roles of intrinsic disorder in protein interaction networks. FEBS J 272(20): 5129-5148, 2005.
 PMID: 16218947. DOI: 10.1111/j.1742-4658.2005.04948.x
- 78 Uversky VN: The alphabet of intrinsic disorder: II. Various roles of glutamic acid in ordered and intrinsically disordered proteins. Intrinsically Disord Proteins 1(1): e24684, 2013. PMID: 28516010. DOI: 10.4161/idp.24684
- 79 Uversky VN: The intrinsic disorder alphabet. III. Dual personality of serine. Intrinsically Disord Proteins 3(1): e1027032, 2015.
 PMID: 28232888. DOI: 10.1080/21690707.2015.1027032
- 80 Babu MM: The contribution of intrinsically disordered regions to protein function, cellular complexity, and human disease.

Biochem Soc Trans *44*(*5*): 1185-1200, 2016. PMID: 27911701. DOI: 10.1042/BST20160172

- 81 Bondos SE, Dunker AK and Uversky VN: On the roles of intrinsically disordered proteins and regions in cell communication and signaling. Cell Commun Signal 19(1): 88, 2021. PMID: 34461937. DOI: 10.1186/s12964-021-00774-3
- 82 Bondos SE, Dunker AK and Uversky VN: Intrinsically disordered proteins play diverse roles in cell signaling. Cell Commun Signal 20(1): 20, 2022. PMID: 35177069. DOI: 10.1186/s12964-022-00821-7
- 83 Malagrinò F, Pennacchietti V, Santorelli D, Pagano L, Nardella C, Diop A, Toto A and Gianni S: On the effects of disordered tails, supertertiary structure and quinary interactions on the folding and function of protein domains. Biomolecules *12(2)*: 209, 2022. PMID: 35204709. DOI: 10.3390/biom12020209
- 84 Potenza E, Di Domenico T, Walsh I and Tosatto SC: MobiDB 2.0: an improved database of intrinsically disordered and mobile proteins. Nucleic Acids Res 43(Database issue): D315-D320, 2015. PMID: 25361972. DOI: 10.1093/nar/gku982
- 85 Piovesan D, Tabaro F, Paladin L, Necci M, Micetic I, Camilloni C, Davey N, Dosztányi Z, Mészáros B, Monzon AM, Parisi G, Schad E, Sormanni P, Tompa P, Vendruscolo M, Vranken WF and Tosatto SCE: MobiDB 3.0: more annotations for intrinsic disorder, conformational diversity and interactions in proteins. Nucleic Acids Res 46(D1): D471-D476, 2018. PMID: 29136219. DOI: 10.1093/nar/gkx1071
- 86 Piovesan D, Necci M, Escobedo N, Monzon AM, Hatos A, Mičetić I, Quaglia F, Paladin L, Ramasamy P, Dosztányi Z, Vranken WF, Davey NE, Parisi G, Fuxreiter M and Tosatto SCE: MobiDB: intrinsically disordered proteins in 2021. Nucleic Acids Res 49(D1): D361-D367, 2021. PMID: 33237329. DOI: 10.1093/nar/gkaa1058
- 87 Li SS: Specificity and versatility of SH3 and other prolinerecognition domains: structural basis and implications for cellular signal transduction. Biochem J 390(Pt 3): 641-653, 2005. PMID: 16134966. DOI: 10.1042/BJ20050411
- 88 Saksela K and Permi P: SH3 domain ligand binding: What's the consensus and where's the specificity? FEBS Lett 586(17): 2609-2614, 2012. PMID: 22710157. DOI: 10.1016/j.febslet. 2012.04.042
- 89 Ermekova KS, Zambrano N, Linn H, Minopoli G, Gertler F, Russo T and Sudol M: The WW domain of neural protein FE65 interacts with proline-rich motifs in Mena, the mammalian homolog of Drosophila enabled. J Biol Chem 272(52): 32869-32877, 1997. PMID: 9407065. DOI: 10.1074/jbc.272.52.32869
- 90 Ingham RJ, Colwill K, Howard C, Dettwiler S, Lim CS, Yu J, Hersi K, Raaijmakers J, Gish G, Mbamalu G, Taylor L, Yeung B, Vassilovski G, Amin M, Chen F, Matskova L, Winberg G, Ernberg I, Linding R, O'donnell P, Starostine A, Keller W, Metalnikov P, Stark C and Pawson T: WW domains provide a platform for the assembly of multiprotein networks. Mol Cell Biol 25(16): 7092-7106, 2005. PMID: 16055720. DOI: 10.1128/MCB.25.16.7092-7106.2005
- 91 Lu PJ, Zhou XZ, Shen M and Lu KP: Function of WW domains as phosphoserine- or phosphothreonine-binding modules. Science 283(5406): 1325-1328, 1999. PMID: 10037602. DOI: 10.1126/science.283.5406.1325
- 92 Yaffe MB and Elia AE: Phosphoserine/threonine-binding domains. Curr Opin Cell Biol 13(2): 131-138, 2001. PMID: 11248545. DOI: 10.1016/s0955-0674(00)00189-7

- 93 Yaffe MB and Smerdon SJ: PhosphoSerine/threonine binding domains: you can't pSERious? Structure 9(3): R33-R38, 2001.
 PMID: 11286893. DOI: 10.1016/s0969-2126(01)00580-9
- 94 Campbell HG, Mehta R, Neumann AA, Rubio C, Baird M, Slatter TL and Braithwaite AW: Activation of p53 following ionizing radiation, but not other stressors, is dependent on the proline-rich domain (PRD). Oncogene 32(7): 827-836, 2013. PMID: 22484427. DOI: 10.1038/onc.2012.102
- 95 Hoyos D, Greenbaum B and Levine AJ: The genotypes and phenotypes of missense mutations in the proline domain of the p53 protein. Cell Death Differ 29(5): 938-945, 2022. PMID: 35383292. DOI: 10.1038/s41418-022-00980-7
- 96 Venot C, Maratrat M, Dureuil C, Conseiller E, Bracco L and Debussche L: The requirement for the p53 proline-rich functional domain for mediation of apoptosis is correlated with specific PIG3 gene transactivation and with transcriptional repression. EMBO J *17(16)*: 4668-4679, 1998. PMID: 9707426. DOI: 10.1093/emboj/17.16.4668
- 97 Guiral M, Bess K, Goodwin G and Jayaraman PS: PRH represses transcription in hematopoietic cells by at least two independent mechanisms. J Biol Chem 276(4): 2961-2970, 2001. PMID: 11054411. DOI: 10.1074/jbc.M004948200
- 98 Swingler TE, Bess KL, Yao J, Stifani S and Jayaraman PS: The proline-rich homeodomain protein recruits members of the Groucho/Transducin-like enhancer of split protein family to corepress transcription in hematopoietic cells. J Biol Chem 279(33): 34938-34947, 2004. PMID: 15187083. DOI: 10.1074/ jbc.M404488200
- 99 Soufi A, Gaston K and Jayaraman PS: Purification and characterisation of the PRH homeodomain: Removal of the Nterminal domain of PRH increases the PRH homeodomain-DNA interaction. Int J Biol Macromol 39(1-3): 45-50, 2006. PMID: 16494938. DOI: 10.1016/j.ijbiomac.2006.01.004
- 100 Gaston K, Tsitsilianos MA, Wadey K and Jayaraman PS: Misregulation of the proline rich homeodomain (PRH/HHEX) protein in cancer cells and its consequences for tumour growth and invasion. Cell Biosci 6: 12, 2016. PMID: 26877867. DOI: 10.1186/s13578-016-0077-7
- 101 Madden SL, Cook DM, Morris JF, Gashler A, Sukhatme VP and Rauscher FJ 3rd: Transcriptional repression mediated by the WT1 Wilms tumor gene product. Science 253(5027): 1550-1553, 1991. PMID: 1654597. DOI: 10.1126/science.1654597
- 102 Madden SL, Cook DM and Rauscher FJ 3rd: A structurefunction analysis of transcriptional repression mediated by the WT1, Wilms' tumor suppressor protein. Oncogene 8(7): 1713-1720, 1993. PMID: 8510918.
- 103 Toska E and Roberts SG: Mechanisms of transcriptional regulation by WT1 (Wilms' tumour 1). Biochem J 461(1): 15-32, 2014. PMID: 24927120. DOI: 10.1042/BJ20131587

Received October 17, 2022 Revised November 5, 2022 Accepted November 10, 2022