

Chemopreventive Action by Ethanol-extracted Brazilian Green Propolis on Post-initiation Phase of Inflammation-associated Rat Colon Tumorigenesis

KENICHIRO DOI, MASAKI FUJIOKA, YUI SOKUZA, MARIKO OHNISHI, MIN GI, MASANORI TAKESHITA, KENJI KUMADA, ANNA KAKEHASHI and HIDEKI WANIBUCHI

Department of Molecular Pathology, Osaka City University Graduate School of Medicine, Osaka, Japan

Abstract. *Background/Aim:* Propolis has since long been utilized in numerous folk medicines with a variety of medicinal properties. In this study, the effects of ethanol-extracted (EEP) and water-extracted (WEP) Brazilian green propolis on the post-initiation phase of inflammation-associated rat colon tumorigenesis were directly compared. *Materials and Methods:* Male F344 rats at 6 weeks of age were subcutaneously injected with 1,2-dimethylhydrazine (DMH) at 40 mg/kg body weight twice during the first week, followed by 1% dextran sodium sulfate (DSS) in drinking water for one week. After a 1-week no-treatment period, animals were administered either basal Oriental MF powdered diet, or 1% EEP or 1% WEP in the basal diet until week 32. *Results:* Post-initiation treatment with EEP significantly reduced the multiplicity of colorectal carcinomas compared to the control ($0.40 \pm 0.13/\text{rat}$ vs. $2.29 \pm 0.84/\text{rat}$, respectively, $p < 0.05$), and EEP also reduced the tumor volume. Immunohistochemically, expression of inflammation-associated proteins inducible nitric oxide synthase, tumor necrotic factor alpha, nuclear factor kappa B and glutathione peroxidase-2 were significantly diminished in colorectal tumors from EEP-treated rats. *Conclusion:* Suppression of inflammation and oxidative stress, which had been triggered by DMH and promoted by DSS, was a primary mechanism by which EEP suppressed carcinogenesis.

Colorectal cancer (CRC) has become a major public health concern worldwide. In the United States 134,490 new cases

This article is freely accessible online.

Correspondence to: Hideki Wanibuchi, MD, Ph.D., Department of Molecular Pathology, Osaka City University Graduate School of Medicine, 1-4-3 Asahi-machi, Abeno-ku, Osaka, 545-8585 Japan. Tel: +81 666453737, Fax: +81 666463093, e-mail: wani@med.osaka-cu.ac.jp

Key Words: Ethanol-extracted propolis, rat, colon cancer, dimethylhydrazine, dextran sodium sulfate, inflammation, oxidative stress.

and 49,190 deaths were estimated to have occurred in 2016 (1), and in Japan it is the leading cause of cancer mortality in women (2). Much is known about the etiologies of CRC, and two critical factors in CRC carcinogenesis are oxidative stress, which is regulated by balancing the production and removal of reactive oxygen and nitrogen species, and inflammation (3-5). These two factors can participate in feedback loops in which carcinogenic steps from initiation to promotion/ progression are repeated over and over again, augmenting the process of carcinogenesis.

Colitis-associated CRC, where crosstalk between chronic inflammation and oxidative stress are likely to be involved in the carcinogenic process (6), has been attracting attention. Regular use of aspirin was shown to reduce the risk of CRC overexpressing cyclooxygenase-2 (COX2) (7). Moreover, aspirin and COX2 inhibitors significantly improved of patients with CRC (8). Therefore, the concept of chemoprevention to reduce the risk of patients with colitis developing CRC and to improve patient long-term outcome is gaining acceptance. Thus, the current idea of disrupting the feedback loop between oxidative stress and inflammation to counteract colon cancer should be further investigated. In order to investigate the underlying mechanisms of action of environmental chemicals, rodent models have been extensively developed (9). To mimic human CRC, addition of dextran sodium sulfate (DSS) is used to cause inflammation after injection with appropriate carcinogenic initiators, such as dimethylhydrazine (DMH) (10, 11) and its bioactive metabolite, azoxymethane (AOM) (12).

Propolis is a naturally-occurring resinous mixture that honey bees collect from tree buds, sap, and other botanical sources. Due to its antiseptic and antimicrobial properties, propolis has long been utilized in folk medicine (13, 14). Because it is a highly complex substance, the chemical composition and biological properties of propolis obtained from different regions, such as that produced in India, Thailand, Poland, China and other countries, can be very different (15-19). Importantly, different extraction processes can also yield different bioactive ingredients (20, 21).

Because of the diversity of the products that are obtained from propolis, a variety of effects have been reported (19). Of particular interest to this study are the potential anti-oxidant, anti-inflammatory, and anti-carcinogenic activities of propolis extracts. The anti-oxidative potential of ethanolic extracts of Brazilian green and red propolis seem to be higher than that of Brazilian brown propolis (21). Water (WEP) and ethanolic (EEP) extracts of Brazilian green propolis possess anti-oxidant activity (22), and an aqueous extraction of Brazilian green propolis exhibited anti-inflammatory effects *in vivo* using mouse models of acute and chronic inflammation (23). A major constituent contained in Brazilian green propolis is artemillin C (3,5-diprenyl-4-hydroxycinnamic acid), which was found to exert anti-oxidative activity in HepG2 cells *in vitro* (24) and potent anti-inflammatory effects on lipopolysaccharide plus interferon gamma-activated macrophages in a dose-dependent manner *in vitro* (25). Although some studies have indicated that propolis has tumor-promoting potential *via* the non-genotoxic mechanisms (26, 27), other studies report that propolis and its chemical constituents are anti-carcinogenic (28, 29).

In vivo, both WEP and EEP significantly inhibited AOM-induced formation of aberrant crypt foci (ACF) in rats when administered during the initiation phase of colon carcinogenesis (30), but post-initiation administration of propolis has been reported not to have a significant effect on ACF formation (31, 32). However, due to the complexity of propolis and its extracts, the effects of post-initiation administration of propolis remain uncertain. Post-initiation inhibition of inflammation is of particular interest to patients with inflammatory bowel disease (IBD) because of their high risk of developing colitis-associated CRC. In this study we, therefore, planned to directly compare EEP and WEP treatment during the post-initiation phase of inflammation-associated CRC using an established rat model. In particular, we aimed to analyze probable mechanisms of action by which EEP and WEP might exert their anti-carcinogenic activity. We believe that our present study will provide valuable data for prevention of inflammation-associated CRC in humans.

Materials and Methods

Chemicals and diet. DMH was purchased from Tokyo Chemical Industry Co., Ltd. (Tokyo, Japan). DSS (molecular weight=36,000-50,000) was from Wako Pure Chemical Industries Ltd. (Osaka, Japan). Ethanolic extracts and water extracts of Brazilian green propolis were kindly supplied by API Co., Ltd. (Gifu, Japan). In this study, all experimental diets contained 1.5% (w/w) dextrin in the basal formula of MF powdered diet (Oriental Yeast Co., Ltd., Tokyo, Japan).

Animal treatment. The protocol of the animal experiment was approved by the Animal Care and Use Committee of the Osaka City University Graduate School of Medicine (no. 08084) and all experiments were conducted in accordance with their guidelines. A total of 127, 5-week-old male Fisher 344 rats were purchased from Charles River Laboratories Japan Inc. (Atsugi, Japan) and maintained

in an animal facility with a temperature of $24 \pm 2^\circ\text{C}$, a humidity of $60 \pm 10\%$ and a 12-h light/dark cycle. Rats were housed in plastic cages (3/cage) with free access to tap water and basal Oriental MF powdered diet containing 1.5% (w/w) dextrin. After a 1-week acclimation period, they were used for the study. Rats were divided into eight body weight-matched groups as follows: group 1 had 32 rats, groups 2 and 3 had 35 rats each, and groups 4-8 had five rats each, as shown in Figure 1. Animals in groups 1-3 were subcutaneously (*s.c.*) injected twice with DMH dissolved in physiological saline (0.9%) at 40 mg/kg body weight (b.w.) during the initial week of the experimental period, followed by administration of 1% DSS in the drinking water for one week. Animals in groups 4-8 were *s.c.* injected with vehicle saline (1 ml each); rats in groups 4 and 5 were administered 1% DSS in the drinking water during the second week and those in groups 6-8 did not have DSS in their drinking water. After a 1-week no-treatment period (third week), rats in groups 2, 4 and 6 were fed basal powdered diet containing 1% EEP (w/w); rats in groups 3, 5 and 7 were fed basal powdered diet containing 1% WEP (w/w) throughout the remainder of the experimental period. Groups 1 and 8 were fed basal diet without EEP or WEP. At week 12, 15 rats each from groups 1-3 were sacrificed under diethyl-ether anesthesia (Nacalai tesque, Kyoto, Japan) and the liver, kidneys and colorectum were excised for histopathological examination. After 32 weeks, all animals were sacrificed under diethyl-ether anesthesia and the liver, kidneys and colorectum were excised for histopathological examination.

Organ and tissue processing. The liver and kidneys were weighed and fixed in 10% phosphate-buffered formalin solution and 4- μm -thick sections were routinely prepared for hematoxylin and eosin (H&E) staining. The colons were prepared as previously described (33). In brief, normal saline (0.9%) was injected into the lumen of the colons and kept for a few minutes for trimming of external connective and adipose tissues. Colons were cut open longitudinally, washed with saline, extended between two filter papers and fixed in 10% formalin solution for more than 24 h at 4°C . At week 12, ACFs were counted as described below. At week 32, mucosal surfaces of the fixed colons were carefully inspected and any visible tumors were recorded. The three dimensions (length, width, depth) of all grossly evident neoplasms were measured for calculation of each tumor volume using the formula: tumor volume (mm^3) = length \times width \times depth $\times \pi/6$ (34). All tumors were prepared for H&E staining and histopathologically diagnosed as tubular adenoma, adenocarcinoma, and signet-ring cell carcinoma with reference to an experimental rat model (35). At least two transverse sections from the proximal, middle, and distal regions of each colorectum were prepared for H&E staining.

Examination of ACF. Fifteen rats each from groups 1-3 were examined for ACF at week 12. After fixation, the colons were dipped in 0.2% methylene blue in distilled water for 1-2 min, briefly washed with distilled water and placed on microscope slides with the mucosal surface uppermost. According to the criteria of Bird (36), ACF were detected at a magnification of $\times 40$ under a light microscope (Olympus BX41; Olympus Optical Co., Ltd., Tokyo, Japan), and the number of ACF in each colonic segment were counted and the number of ACFs in each ACF were also evaluated (classified as 1AC, 2ACs, 3ACs and ≥ 4 ACs). After counting and evaluating ACF, tumors were prepared for H&E staining and histopathological diagnosis.

Immunohistochemical (IHC) staining for proliferating cell nuclear antigen (PCNA), adenomatous polyposis coli (APC), β -catenin,

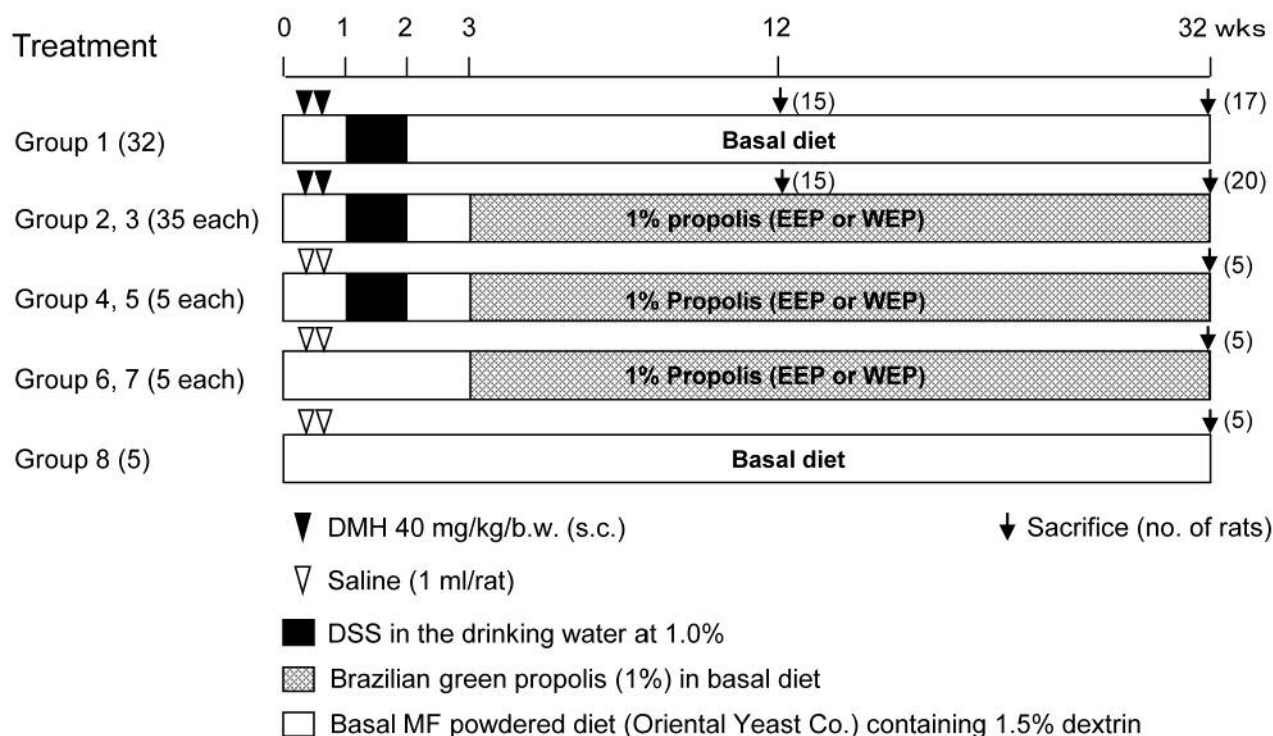

Figure 1. Experimental protocol for inflammation-associated rat colon carcinogenesis. A total of 127, 6-week-old male F344 rats were divided into eight groups. Animals in groups 1-3 were subcutaneously (s.c.) injected twice with 1,2-dimethylhydrazine (DMH) dissolved in physiological saline (40 mg/kg body wt.) during the first week. DMH treatment was followed by a 1-week-administration of 1% dextran sodium sulfate (DSS) in the drinking water during the second week. Rats in group 4-8 were s.c. injected with 1 ml of saline and group 4 and 5 rats were administered 1% DSS during the second week. All animals were maintained without any chemical treatment during the third week. At the beginning of the fourth week, group 2, 4 and 6 rats were fed 1% ethanol-extracted propolis (EEP); group 3, 5 and 7 rats were fed 1% water-extracted propolis (WEP); and group 1 and 8 rats were fed basal MF powdered diet containing 1.5% dextrin. Administration of EEP or WEP was continued until the end of the 32nd-week. At week 12, 15 rats each from groups 1-3 were sacrificed for analysis of aberrant crypt foci (ACF) and all remaining animals were sacrificed at the end of week 32.

inducible nitric oxide synthase (iNOS), COX2, nuclear factor kappa B (NF- κ B), tumor necrosis factor alpha (TNF α) and glutathione peroxidase-2 (GPX2) in colonic tumors at week 32. Immunohistochemical staining for PCNA, APC, β -catenin, iNOS, COX2, NF- κ B, TNF α and GPX2 were conducted using the avidin-biotin-peroxidase complex (ABC) method (Vectastain ABC kit; Vector Laboratories, Burlingame, CA, USA). Four-micrometer-thick serial sections were sequentially treated with 10 mM citrate buffer (pH 6.0) in a microwave at 98°C for 25 min, 3% H₂O₂ for 5 min, washed 3 times (5 min each) with PBS (pH 7.2), incubated with normal serum (horse or goat) for 15 min for blocking, followed by overnight incubation with primary antibodies at 4°C, as follows: mouse monoclonal anti-PCNA (diluted 1:100; DAKO Japan Co., Ltd., Kyoto, Japan); mouse monoclonal anti-APC (diluted 1:1,000; BD Biosciences, San Jose, CA, USA); mouse monoclonal anti- β -catenin diluted 1:100 (BD Biosciences), mouse monoclonal anti-iNOS diluted 1:200 (BD Biosciences); mouse monoclonal anti-COX2 diluted 1:500 (BD Biosciences); mouse monoclonal anti-NF- κ B p65 (sc-8008, diluted 1:100; Santa Cruz Biotechnology, Dallas, TX, USA); rabbit polyclonal anti-TNF α (ab6671, diluted 1:100; Abcam, Cambridge, MA, USA); goat polyclonal anti-GPX2 (NB100-1888, diluted 1:100; Novus Biologicals, Littleton, CO, USA). The following day, slides were incubated with appropriate biotin-labeled secondary IgG for 30

min, ABC reagent for 30 min, visualized with 3,3'-diaminobenzidine tetrahydrochloride (DAB) (Wako Pure Chemical Industries Ltd.), and counterstained with hematoxylin.

IHC evaluation of colonic tumors at week 32. All IHC analysis was carried out under a light microscope at $\times 400$ magnification. For assessment of APC and β -catenin, a total of 58, 14 and 37 tumors were randomly selected from group 1, 2 and 3 rats, respectively (rats in groups 4-8 did not develop any tumors). Tumors (adenomas and adenocarcinomas) with positive APC or β -catenin staining of $\geq 10\%$ epithelial cell nuclei were defined as IHC-positive. For iNOS and COX2, each tumor was divided into epithelial and stromal areas (stroma contains fibroblasts, lymphocytes, plasma cells, endothelial cells and others), and the scoring was carried out in accordance with the following criterion: -, none; \pm , partially stained; +, mild to moderately stained in $< 50\%$ cells; ++, mild to moderately stained in $\geq 50\%$ cells, which could include some strongly stained cells; +++, majority of the cells were strongly stained.

For assessment of NF- κ B, TNF α and GPX2, a total of 71, 19 and either 41 or 44 tumors (see Table VI) from group 1-3 rats, respectively, were evaluated. Most of the epithelial cells exhibited at least faint positive staining for these three proteins. Therefore, the scoring for tumor epithelium was as follows: -, none; \pm , faintly stained or partially

Table I. Average intake of water and diet, and estimated propolis intake.

Group	Treatment	Average intake (g/rat/day)		Estimated propolis intake in rats		Equivalent propolis intake in human (g/person/day) ^a
		Water	Diet	(g/kg/day)	Total duration (g/kg)	
1	DMH+DSS→Basal	17.8	13.5	0	0	0
2	DMH+DSS→EEP	18.9	13.6	0.43	89.8	25.6
3	DMH+DSS→WEP	17.7	13.6	0.42	89.2	25.5
4	DSS→EEP	18.2	13.7	0.43	89.5	25.6
5	DSS→WEP	16.9	13.7	0.43	91.2	26.1
6	EEP	18.9	14.3	0.44	93.3	26.7
7	WEP	18.4	14.2	0.44	91.7	26.2
8	Basal	18.1	14.8	0	0	0

DMH: 1,2-Dimethylhydrazine; DSS: dextran sodium sulfate; EEP: ethanol-extracted propolis; WEP: water-extracted propolis. ^aFor a human with a body weight of 60 kg.

Table II. Final body and organ weights at weeks 12 and 32. Values are the mean±SD.

Group	Treatment	No. of rats	Final body weight (g)	Relative organ weight (g/100g b.w.)	
				Liver	Kidneys
Week 12					
1	DMH+DSS	15	317.1±3.5	2.7±0.1	0.57±0.02
2	DMH+DSS→EEP	15	316.1±3.7	2.8±0.1*	0.59±0.02*
3	DMH+DSS→WEP	15	312.9±3.2	2.7±0.1	0.58±0.02
Week 32					
1	DMH+DSS	17	369.7±20.5	2.6±0.1	0.58±0.04
2	DMH+DSS→EEP	20	368.3±12.0	2.8±0.1*	0.58±0.02
3	DMH+DSS→WEP	20	369.4±24.7	2.6±0.1	0.57±0.03
4	DSS→EEP	5	359.0±14.7	2.8±0.1	0.58±0.03
5	DSS→WEP	5	368.3±14.6	2.6±0.1	0.56±0.02
6	EEP	5	368.1±14.6	2.8±0.1**	0.57±0.02
7	WEP	5	370.0±19.4	2.6±0.1	0.58±0.01**
8	Basal diet	5	388.5±17.7	2.7±0.1	0.55±0.01

DMH: 1,2-Dimethylhydrazine; DSS: dextran sodium sulfate; EEP: ethanol-extracted propolis; WEP: water-extracted propolis. Significantly different from *group 1 and **group 8 at $p < 0.05$.

positive; +, majority of the cells were mildly stained; ++, majority of the cells were moderately stained; +++, majority of the cells were markedly stained. On the other hand, the positively stained stromal cells were individually countable; therefore the scoring of stromal cells in each tumor was as follows: -, none; ±, >0 and ≤5% cells were positive; +, >5 and ≤25% cells were positive; ++, >25 and ≤50% cells were positive; +++, >50% cells were positively stained.

For evaluation of PCNA-positive cells, 10 or more tumors from group 1-3 rats were randomly stained, and >1,000 epithelial cells were counted in each tumor. Data are expressed as the percentages of positive cells.

TUNEL staining in colorectal tumors. At week 32, staining for terminal deoxynucleotidyl transferase-mediated deoxyuridine triphosphate nick-end labeling (TUNEL) was performed using an ApopTag® Peroxidase *In Situ* Apoptosis Detection Kit (CHEMICON®

Table III. Colonic aberrant crypt foci (ACF) formation at week 12. Values are the mean±SD.

Group Treatment	Average number of ACF		
	G1 (n=15) DMH+DSS	G2 (n=15) DMH+DSS→EEP	G3 (n=15) DMH+DSS→WEP
1 AC	14.2±4.8	12.8±5.4	16.6±7.6
2 ACs	18.0±8.6	16.3±8.0	20.3±7.8
3 ACs	17.7±7.4	16.5±7.0	19.4±8.4
≥4 ACs	34.1±20.4	33.3±18.9	38.7±18.1
Total ACF	84.0±34.8	78.9±34.2	95.0±34.4

DMH: 1,2-Dimethylhydrazine; DSS: dextran sodium sulfate; EEP: ethanol-extracted propolis; WEP: water-extracted propolis; AC: aberrant crypt.

Table IV. Incidence (%) in rats bearing colorectal tumors at week 12 and 32.

Group	Treatment	No. of rats	Ad	AC	Sig	Carcinomas ^a	Total tumors
Week 12							
1	DMH+DSS	15	2 (13.3%)	2 (13.3%)	2 (13.3%)	4 (26.7%)	5 (33.3%)
2	DMH+DSS→EEP	15	3 (20.0%)	3 (20.0%)	1 (6.7%)	4 (26.7%)	5 (33.3%)
3	DMH+DSS→WEP	15	1 (6.7%)	2 (13.3%)	0	2 (13.3%)	2 (13.3%)
Week 32							
1	DMH+DSS	17	6 (35.3%)	10 (58.8%)	2 (11.8%)	11 (64.7%)	11 (64.7%)
2	DMH+DSS→EEP	20	7 (35%)	7 (35%)	0	7 (35%)	10 (50%)
3	DMH+DSS→WEP	20	8 (40%)	11 (55%)	0	11 (55%)	12 (60%)
4	DSS→EEP	5	0	0	0	0	0
5	DSS→WEP	5	0	0	0	0	0
6	EEP	5	0	0	0	0	0
7	WEP	5	0	0	0	0	0
8	Basal diet	5	0	0	0	0	0

DMH: 1,2-Dimethylhydrazine; DSS: dextran sodium sulfate; EEP: ethanol-extracted propolis; WEP: water-extracted propolis; Ad: adenoma; AC: adenocarcinoma; Sig: signet-ring cell carcinoma; ^aCarcinomas include both AC and Sig.

International, Inc., Billerica, MA, USA). Sections were first incubated with 20 µg/ml proteinase K in PBS for 15 min, then sequentially treated with 3% H₂O₂ for 5 min, 75 µl of Equilibration buffer for 10 s, 55 µl of Working Strength TdT enzyme at 37°C for 1 h, Working Strength Stop/Wash Buffer for 10 min and 65 µl of Anti-Digoxigenin Peroxidase Conjugate for 30 min. TUNEL-positive nuclei were visualized with DAB, followed by hematoxylin counterstaining, and >2000 epithelial cells were counted in each tumor at a magnification of ×400 (n=15, 12 and 13 in groups 1-3, respectively).

Statistical analysis. Statistical analysis was performed with the aid of GraphPad Prism, Ver.6.0 (GraphPad Software, Inc., La Jolla, CA, USA). Numerical values for each group were routinely subjected to F-test, followed by parametric unpaired *t*-test, and are primarily expressed as mean±standard deviation (SD). Tumor multiplicity (number/rat), tumor volume (volume/each tumor), and PCNA and TUNEL data are expressed as mean±standard error of mean (SEM). Tumor incidence and IHC scoring data were analyzed by either χ^2 or Fisher's exact probability test, according to the minimum number of samples in each setting. For all cases, a value of $p < 0.05$ was considered to be statistically significant.

Results

General condition of the animals. In general, all animals survived until sacrifice. Throughout the experiment, water intake tended to be higher in the 1% EEP-treated rats (groups 2, 4 and 6), while food consumption did not vary (Table I). Table II summarizes the final body weights and relative liver and kidney weights of animals in all groups. Final body weights did not vary between the groups at either week 12 or week 32. At week 12, relative liver (2.8±0.1) and kidney (0.59±0.02) weights in group 2 rats (DMH+DSS→EEP) were significantly higher than those in group 1 rats ($p < 0.05$). At week 32, relative liver weights in group 2 rats (2.8±0.1) were significantly higher than those in group 1 rats (2.6±0.1). Similarly, relative liver weights in group 6 rats (2.8±0.1) were

higher than the no-treatment control group 8 rats (2.7±0.1). Taken together, 1% EEP may have increased relative liver weights with/without carcinogen treatment. However, these changes in relative weights were less than 10%, which were not regarded as toxic to the animals.

In this study, the propolis intake was calculated from the food intake per rat. Daily intake of EEP and WEP were calculated to be 0.42-0.44 g/kg b.w. A previous study showed the median lethal dose (LD₅₀) of propolis and its flavonoids in an acute oral toxicity test to be 4-8 g/kg in rats, and no adverse effects were seen in rats administered 2.74 g/kg b.w./day for 60 days *via* their drinking water (37). Two-year feeding of 2.5% EEP, corresponding to 1-2 g/kg/day, revealed no carcinogenicity in any organs in male or female rats (38). Therefore, daily intake of 0.42-0.44 g/kg of EEP and WEP by rats appears to be well below toxic levels. Consumption of 0.42-0.44 g/kg/day in rats corresponds to a daily intake of approximately 26 g by a 60 kg person, but many Japanese companies suggest recommended doses of commercially available propolis ranging from 100 to 500 mg/person/day. However, there are no studies reporting accurate toxicity data of propolis in humans.

Post-initiation treatment with propolis did not alter ACF formation nor tumor yield at week 12. As shown in Table III, post-initiation treatment with 1% propolis did not significantly alter ACF formation in colonic mucosa (group 1-3). Similarly, there were no differences in tumor incidences at week 12 (Table IV). These results are consistent with previous reports that post-initiation treatment with EEP or WEP did not inhibit colonic ACF formation (31, 32), while administration during the initiation period was very effective (30). Taken together, post-initiation treatment with either EEP or WEP does not appear to significantly alter the early steps of colon carcinogenesis *in vivo*.

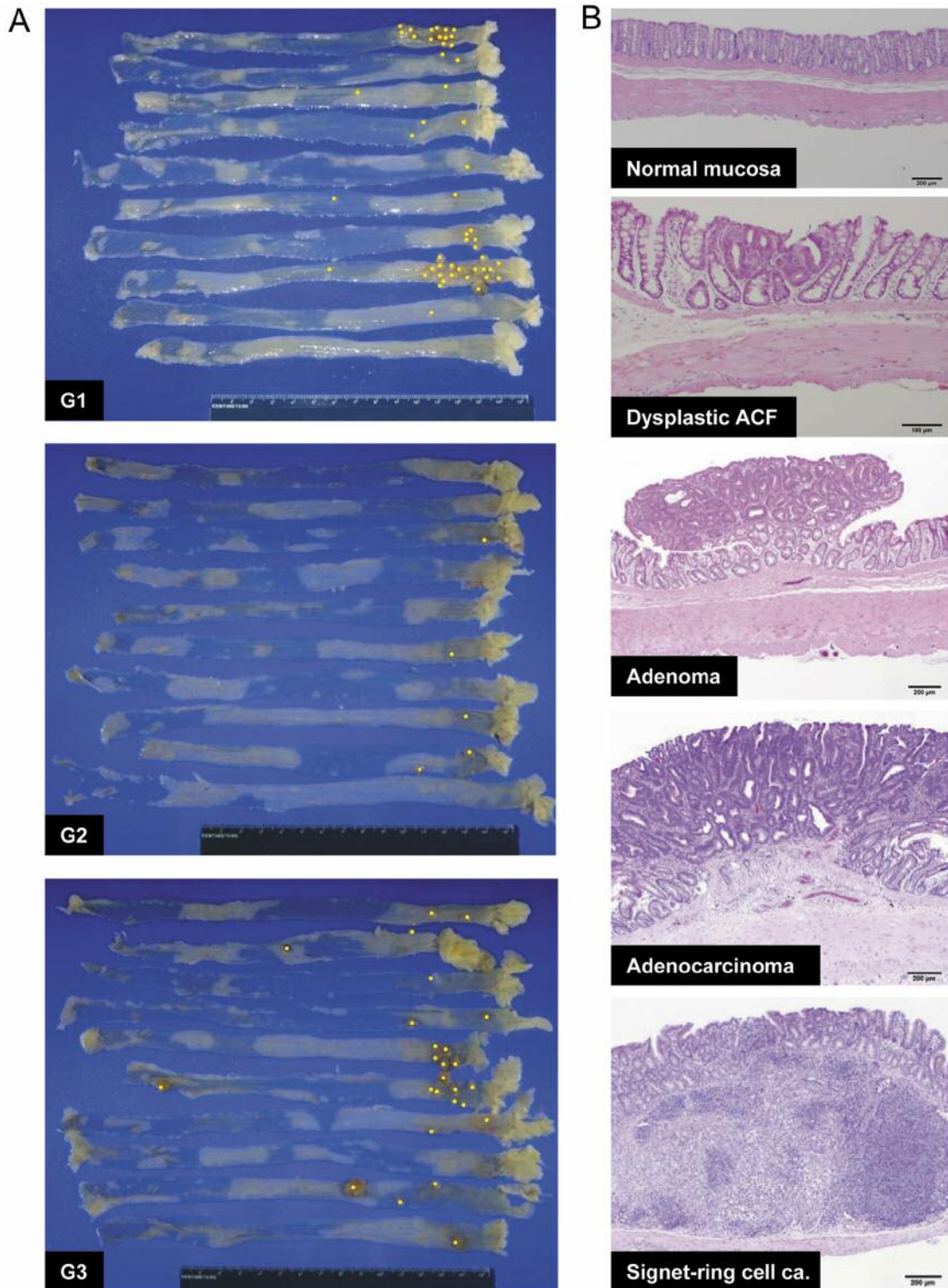

Figure 2. Representative features of the rat colons and tumors at week 32. A: Macroscopic features of the colorectum. Colorectums at week 32 from 10 rats each in groups (G) 1-3 are displayed. Yellow dots indicate each tumor visible on the surface of the extended colorectum. Tumor numbers appear to be reduced in G2 compared with the control G1. Rats of G3 had more large-sized tumors than G1 or G2 rats. B: Microscopic features of colorectal tumors. Chemically induced colorectal tumors are considered to develop sequentially from normal-appearing mucosa to dysplastic aberrant crypt foci (ACF), followed by adenoma and finally adenocarcinoma. Signet-ring cell carcinoma tended to arise from sub-mucosal lymphoid tissues. The histopathology of these neoplastic lesions was well correlated to their sizes. Bars=200 μ m, except for dysplastic ACF=100 μ m.

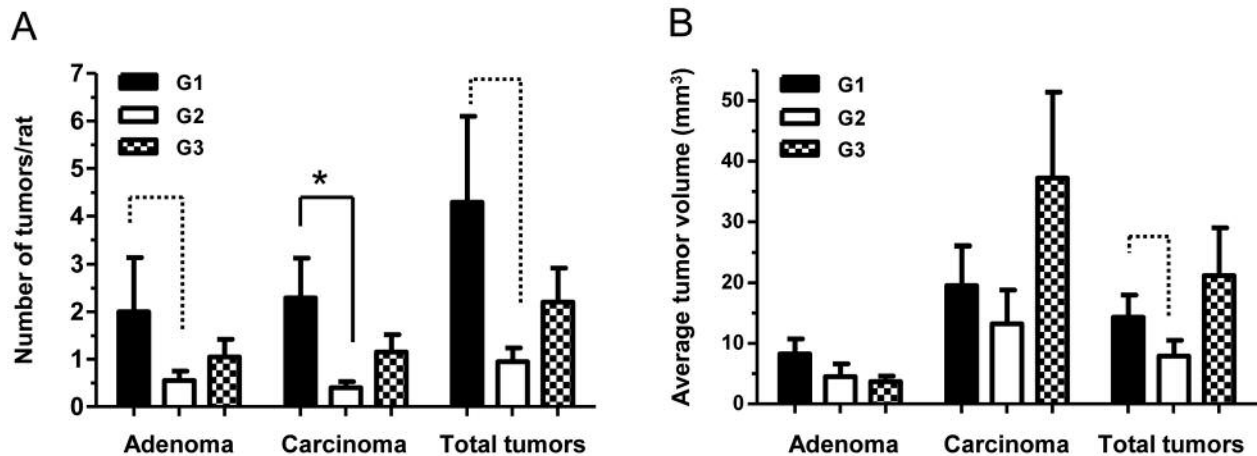

Figure 3. Colorectal tumor multiplicity and volume at week 32. At 32 weeks, all colorectal tumors were histopathologically confirmed. Tumor multiplicity (A) and tumor volume (B) were calculated for adenomas, carcinomas, and total tumors for each treatment group. Data are expressed as the mean \pm SEM. Dashed lines indicate a tendency for difference between the groups 1 and 2, with *p*-values of 0.2262 (adenoma multiplicity), 0.0861 (total tumor multiplicity) and 0.1598 (total tumor volume). *Statistically significant difference between the groups at $p < 0.05$.

Post-initiation treatment with EEP but not WEP significantly reduced colonic tumor yield at week 32. At week 32, a total of 71 tumors were generated in the 17 group-1 rats, 19 tumors in the 20 group-2 rats, and 44 tumors in the 20 group-3 rats. No tumors were found in the the 8 rats of group 4. Representative appearances of rat colons (10 rats from each group) are shown in Figure 2A, displaying an apparently lower number of tumors in the colons of group 2 rats, as illustrated by the yellow dots. Each tumor was histopathologically diagnosed and representative microscopic findings are shown in Figure 2B. Typically, in chemically induced models, colon tumorigenic processes progress from normal mucosa to dysplastic ACF, tubular adenoma, and then adenocarcinoma. In addition, signet-ring cell carcinoma tends to arise from the region near the submucosal lymphoid tissue. The tumor incidence at weeks 12 and 32 are summarized in Table IV. Although post-initiation treatment with propolis would not be expected to alter the early stages of colon tumorigenesis and did not appear to affect tumor development at week 12 or adenoma incidence at week 32, the incidence of carcinoma did tend to decrease in group 2 rats (35%) compared to control group 1 rats (64.7%) at week 32.

The most notable findings were the effects of EEP on tumor multiplicity and tumor volume data (Figure 3). The 17 control group 1 rats had 37 carcinomas (adenocarcinoma plus signet-ring cell carcinoma) and 34 adenomas, the 20 EEP-treated G2 rats had 8 carcinomas and 11 adenomas, and the 20 WEP-treated G3 rats had 23 carcinomas and 21 adenomas. As shown in Figure 3A, the average number of carcinomas/rat was significantly lower in group 2 rats compared to group 1 rats ($p = 0.0398$ by Welch's *t*-test). Carcinoma multiplicity in group 3 rats also tended to decrease, but without statistical significance. No statistical significances were obtained in

multiplicities of adenoma or total tumor numbers. However, EEP administration apparently affected the colonic mucosa (as described below), possibly reducing the number of adenomas as well as carcinomas. It should be noted that compared to controls, the average tumor volume seemed to be lower ($p = 0.1598$ by Welch's *t*-test) only in the EEP-treated rats (group 2). In contrast, the average carcinoma size was actually increased by WEP treatment compared to the group 1 controls. Thus, WEP failed to suppress tumorigenesis significantly in the post-initiation phase.

Post-initiation treatment with EEP significantly suppressed inflammation and oxidative stress. It is widely accepted that colon carcinogenesis is driven by a series of mutations and alterations of multiple genes. The early steps of colon carcinogenesis can be triggered by *Apc* gene mutation, followed by nuclear accumulation of β -catenin protein, which may enhance ACF formation and tumorigenesis (39). In the present study, treatment with EEP did not reduce the nuclear staining of APC nor increase nuclear staining β -catenin in tumor epithelial cells at week 32 (Table V). Nor did EEP treatment affect ACF formation at week 12 (Table III), cell proliferation at week 32 (PCNA-positive cells; Table V), or apoptosis at week 32 (TUNEL staining; Table V). Notably, while expression of the inflammation-inducible form of cyclooxygenase, COX2, in colorectal tumors was not affected by EEP or WEP treatment, iNOS expression was significantly down-regulated in the stromal cells of the tumors from EEP-treated rats (Table V). Moreover, protein expression levels for TNF α , NF- κ B and GPX2 were significantly diminished in many of the tumors from EEP-treated but not WEP-treated rats (Table VI). Similar patterns were also observed in normal-

Table V. Immunohistochemical (IHC) evaluation of colorectal tumors at week 32.

Group Treatment	G1 DMH+DSS→Basal	G2 DMH+DSS→EEP	G3 DMH+DSS→WEP
IHC positivity			
No. of tumors examined	n=15	n=10	n=11
PCNA index ^a	55.6±2.2	54.9±2.3	50.9±1.8
No. of tumors examined	n=15	n=12	n=13
TUNEL ^a	0.32±0.03	0.32±0.03	0.27±0.02
No. of tumors examined	n=58	n=14	n=37
APC ^b	46.6% (27/58)	35.7% (5/14)	43.2% (16/37)
β-catenin ^b	62.1% (36/58)	50.0% (7/14)	67.6% (25/37)
iNOS^c			
Epithelial cells			
-	41.4% (24/58)	42.9% (6/14)	29.7% (11/37)
±	12.1% (7/58)	35.7% (5/14)	16.2% (6/37)
+	46.6% (27/58)	21.4% (3/14)	54.1% (20/37)
Stromal cells			
-	17.2% (10/58)	42.9% (6/14)*	16.2% (6/37)
±	72.4% (42/58)	57.1% (8/14)	75.7% (28/37)
+	10.3% (6/58)	0% (0/14)	8.1% (3/37)
COX2^c			
Epithelial cells			
-	24.1% (14/58)	28.6% (4/14)	8.1% (3/37)
±	70.7% (41/58)	71.4% (10/14)	89.2% (33/37)
+	5.2% (3/58)	0% (0/14)	2.7% (1/37)
Stromal cells			
-	0%	0%	0%
+	12.1% (7/58)	7.1% (1/14)	10.8% (4/37)
++	69.0% (40/58)	71.4% (10/14)	73.0% (27/37)
+++	19.0% (11/58)	21.4% (3/14)	16.2% (6/37)

DMH: 1,2-Dimethylhydrazine; DSS: dextran sodium sulfate; EEP: ethanol-extracted propolis; WEP: water-extracted propolis. *Significantly different from G1 at $p < 0.05$ (χ^2 test). ^aIn epithelium of randomly selected colonic tumors and the data are expressed as mean positivity±SEM. ^bpositivity: ≥10% of positively stained nuclei in colonic tumor epithelial cells; ^c-, none; ±, faintly and partially stained; +, mild-moderately stained in ≤50% cells; ++, mild-moderately stained in >50% cells and/or strongly stained in ≤50% cells; +++, strongly stained in >50% cells.

appearing colonic mucosa adjacent to each tumor (data not shown). These findings suggest that suppression of inflammation and oxidative stress by EEP very likely contributed to the reduction of colorectal tumor number and size in EEP-treated rats.

Discussion

We found that ethanol-extracted Brazilian green propolis exhibited an anti-inflammatory potential when administered in the post-initiation phase of inflammation associated CRC, significantly reducing tumor burden. To our knowledge, this is the first study directly comparing the effects of EEP and WEP treatment on inflammation-associated rat colon tumorigenesis. Our results strongly suggest that there is a positive relationship between the anti-oxidative potential and anti-tumorigenic efficacy of EEP, suggesting that co-administration of EEP, and possibly other naturally occurring anti-oxidative agents, with

commercially available non-steroidal anti-inflammatory drugs may synergize to prevent colitis-associated CRC in patients with IBD.

The rat model of colon carcinogenesis used in this study utilized DMH to initiate multi-step carcinogenesis. Although DMH can cause direct injury to colonic mucosa, it can also be metabolically activated by the cytochrome *P450* (CYP) 2E1 enzyme in the liver (40). Propolis has an inhibitory effect of CYP2E1 activity (41, 42); therefore, pre-treatment with propolis before carcinogen exposure might reduce CYP2E1 activity, resulting in inhibition of DMH-mediated colon genotoxicity, as reported elsewhere (31). The present study was designed to investigate the effect of propolis on the post-initiation stage of colon carcinogenesis; accordingly, propolis was administered to rats beginning 2 weeks after the final DMH injection. Consequently, EEP-mediated reduction of tumor burden was not achieved through its effects on CYP2E1 activity. Thus, while tumor burden was reduced at 32 weeks,

Table VI. Immunohistochemical (IHC) scoring in colorectal tumors at week 32. A total of 71, 19 and 44 (or 41) colorectal tumors were examined by IHC for inflammation- and oxidative stress-related proteins glutathione peroxidase-2 (GPX2), nuclear factor-kappa B (NF- κ B) and tumor necrosis factor alpha (TNF α). IHC scoring in the cytoplasm for GPX2, NF- κ B and TNF α was performed using the criterion: -, none; \pm , faintly stained in some epithelial areas, or fewer than 5% of stromal cells were positively stained; +, mildly stained in the cytoplasm of epithelial cells, or \geq 5 to <25% stromal cells were positive; ++, moderately stained in the majority of the epithelial cells, or \geq 25 to <50% stromal cells were positive; +++, strongly stained in the majority of the epithelial cells or \geq 50% stromal cells were positive.

	Group Treatment	G1 DMH+DSS \rightarrow Basal	G2 DMH+DSS \rightarrow EEP	G3 DMH+DSS \rightarrow WEP
NF-κB scoring				
Tumors examined		n=71	n=19	n=44
Epithelial cells	-	0%	0%	0%
	\pm	19.7% (14/71)	42.1% (8/19)*	31.8% (14/44)
	+	62.0% (44/71)	52.6% (10/19)	54.5% (24/44)
	++	18.3% (13/71)	5.3% (1/19)	13.6% (6/44)
	+++	0%	0%	0%
Stromal cells	-	0%	0%	0%
	\pm	0%	0%	0%
	+	19.7% (14/71)	31.6% (6/19)	4.5% (2/44)**
	++	56.3% (40/71)	63.2% (12/19)	52.3% (23/44)
	+++	23.9% (17/71)	5.3% (1/19)	43.2% (19/44)**
TNFα scoring				
Tumors examined		n=71	n=41	
Epithelial cells	-	0%	31.6% (6/19)*	0%(d)
	\pm	56.3% (40/71)	36.8% (7/19)	19.5% (8/41)*
	+	43.7% (31/71)	26.3% (5/19)	56.1% (23/41)
	++	0%	5.3% (1/19)	22.0% (9/41)*
	+++	0%	0%	2.4% (1/41)
Stromal cells	-	5.6% (4/71)	47.4% (9/19)*	2.4% (1/41)**
	\pm	31.0% (22/71)	21.1% (4/19)	9.8% (4/41)*
	+	50.7% (36/71)	21.1% (4/19)*	41.5% (17/41)
	++	12.7% (9/71)	10.5% (2/19)	39.0% (16/41)**
	+++	0%	0%	7.3% (3/41)
GPX2 scoring				
Tumors examined		n=71	n=41	
Epithelial cells	-	0%	0%	0%
	\pm	5.6% (4/71)	15.8% (3/19)	0%
	+	15.5% (11/71)	21.1% (4/19)	34.1% (14/41)
	++	76.1% (54/71)	63.2% (12/19)	63.4% (26/41)
	+++	2.8% (2/71)	0%	2.4% (1/41)
Stromal cells	-	0%	0%	0%
	\pm	4.2% (3/71)	26.3% (5/19)*	0%
	+	18.3% (13/71)	21.1% (4/19)	12.2% (5/41)
	++	50.7% (36/71)	52.6% (10/19)	78.0% (32/41)
	+++	26.8% (19/71)	0%*	9.8% (4/41)

Significantly different at $p < 0.05$ from *group 1 (Fisher's exact probability or χ^2 test), and **group 2 (Fisher's exact probability test).

post-initiation treatment was insufficient to inhibit formation of ACF or tumors at week 12.

Inflammatory cells such as neutrophils and macrophages are able to generate reactive oxygen and nitrogen species, such as O₂⁻ radicals, H₂O₂, HOCl, and nitric oxide, which can induce DNA damage, DNA mutations and chromosomal aberrations. Activated neutrophils and macrophages also express inflammatory cytokines including TNF α , which can activate NF- κ B signaling that plays a central role in multiple human diseases (4, 43). Inflammation-activated NF- κ B leads to

transcriptional up-regulation of downstream molecules, including anti-oxidative GPX2, a selenium-dependent glutathione peroxidase which exerts hydrogen peroxide-reducing activity in gastrointestinal mucosa (44), and iNOS. Therefore, chronic inflammation can result in expression of GPX2 and iNOS as well as TNF α and NF- κ B. However, it has been reported that artemisinin C, a major active component of Brazilian green propolis, can strongly suppress the activity of inflammation-related macrophages, resulting in significant suppression of NF- κ B (p65) and TNF α *in vitro* (25). Our data

clearly show suppression of TNF α , NF- κ B, GPX2, and iNOS in tumors that developed in rats administered EEP, but not WEP.

The molecular mechanisms of action by propolis and its components involve a wide spectrum of biological functions, and induction of apoptosis has been considered to be a significant mode of action (28-30); however, induction of apoptosis in EEP-administered rats was not observed in this study. Nevertheless, it is highly likely that EEP contains proapoptotic component(s). For example, Kumazaki *et al.* reported that the major constituents of propolis such as artemisinin, cinnarigenin, and drupanin induced both intrinsic and extrinsic apoptosis in human colon cancer cells through the up-regulation of *miR-143* and suppression of the target genes, such as mitogen-activated protein kinase/extracellular signal-regulated kinase 5 and *c-MYC* (45). Therefore, our observation that post-initiation-administered EEP lacked apoptosis-inducing activity requires additional confirmation. In addition, it has been reported that propolis and its components may possess immunomodulatory functions that can activate innate antitumor immune surveillance and responses (14). This possibly also warrants further investigation.

Our data strongly suggest that malignant progression from adenoma to carcinoma was effectively suppressed by EEP. Recently, Kakehashi *et al.* demonstrated that 2-year administration of 2.5% EEP in the diet exerted anticarcinogenic potential and significantly reduced the incidence of several naturally occurring tumors in male and female rats (38). These results taken together with the results of the present study suggest that propolis could be developed as a supportive product targeting patients with IBD, including patients with ulcerative colitis and Crohn's disease, who may continuously need anti-inflammatory drugs.

In conclusion, EEP reduced tumor burden in DMH/DSS-treated rats by suppressing malignant progression from adenoma to carcinoma. Suppression of inflammation and oxidative stress is one demonstrable mechanism of action by which post-initiation phase administration of EEP led to this anti-carcinogenic response. However, additional studies are warranted to further clarify the mechanisms by which Brazilian green propolis exerts *in vivo*.

Acknowledgements

The Authors thank Rie Onodera, Keiko Sakata and Yuko Hisabayashi for their technical assistance. This study was supported in part by a grant from the Ministry of Education, Culture, Sports, Science and Technology of Japan.

References

- Siegel RL, Miller KD and Jemal A: Cancer statistics, 2016. *CA Cancer J Clin* 66: 7-30, 2016.
- Watanabe T, Itabashi M, Shimada Y, Tanaka S, Ito Y, Ajioka Y, Hamaguchi T, Hyodo I, Igarashi M, Ishida H, Ishihara S, Ishiguro M, Kanemitsu Y, Kokudo N, Muro K, Ochiai A, Oguchi M, Ohkura Y, Saito Y, Sakai Y, Ueno H, Yoshino T, Boku N, Fujimori T, Koinuma N, Morita T, Nishimura G, Sakata Y, Takahashi K, Tsuruta O, Yamaguchi T, Yoshida M, Yamaguchi N, Kotake K and Sugihara K: Japanese Society for Cancer of the Colon and Rectum. Japanese Society for Cancer of the Colon and Rectum (JSCCR) Guidelines 2014 for treatment of colorectal cancer. *Int J Clin Oncol* 20: 207-239, 2015.
- Raskov H, Pommergaard HC, Burchardt J and Rosenberg J: Colorectal carcinogenesis-update and perspectives. *World J Gastroenterol* 20: 18151-18164, 2014.
- Klaunig JE, Kamendulis LM and Hocevar BA: Oxidative stress and oxidative damage in carcinogenesis. *Toxicol Pathol* 38: 96-109, 2010.
- Ullman TA and Itzkowitz SH: Intestinal inflammation and cancer. *Gastroenterology* 140: 1807-1816, 2011.
- Guina T, Biasi F, Calfapietra S, Nano M and Poli G: Inflammatory and redox reactions in colorectal carcinogenesis. *Ann NY Acad Sci* 1340: 95-103, 2015.
- Chan AT, Ogino S and Fuchs CS: Aspirin and the risk of colorectal cancer in relation to the expression of COX2. *N Engl J Med* 356: 2131-2142, 2007.
- Ng K, Meyerhardt JA, Chan AT, Sato K, Chan JA, Niedzwiecki D, Saltz LB, Mayer RJ, Benson AB 3rd, Schaefer PL, Whittom R, Hantel A, Goldberg RM, Venook AP, Ogino S, Giovannucci EL and Fuchs CS: Aspirin and COX2 inhibitor use in patients with stage III colon cancer. *J Natl Cancer Inst* 107: dju345, 2015.
- Cohen SM and Arnold LL: Chemical carcinogenesis. *Toxicol Sci* 120: S76-S92, 2011.
- Toyoda-Hokaiwado N, Yasui Y, Muramatsu M, Masumura K, Takamune M, Yamada M, Ohta T, Tanaka T and Nohmi T: Chemopreventive effects of silymarin against 1,2-dimethylhydrazine plus dextran sodium sulfate-induced inflammation-associated carcinogenicity and genotoxicity in the colon of gpt delta rats. *Carcinogenesis* 32: 1512-1517, 2011.
- Arigesavan K and Sudhandiran G: Carvacrol exhibits anti-oxidant and anti-inflammatory effects against 1, 2-dimethyl hydrazine plus dextran sodium sulfate induced inflammation associated carcinogenicity in the colon of Fischer 344 rats. *Biochem Biophys Res Commun* 461: 314-320, 2015.
- Kim SL, Liu YC, Seo SY, Kim SH, Kim IH, Lee SO, Lee ST, Kim DG and Kim SW: Parthenolide induces apoptosis in colitis-associated colon cancer, inhibiting NF- κ B signaling. *Oncol Lett* 9: 2135-2142, 2015.
- Burdock GA: Review of the biological properties and toxicity of bee propolis (Propolis). *Food Chem Toxicol* 36: 347-363, 1998.
- Sforcin JM: Propolis and immune system: a review. *J Ethnopharmacology* 113: 1-14, 2007.
- Choudhari MK, Haghniaz R, Rajwade JM and Paknikar KM: Anticancer activity of Indian stingless bee propolis: an *in vitro* study. *Evid Based Complement Alternat Med* 2013: 928280, 2013.
- Teerasripreecha D, Phuwapraisrisan P, Puthong S, Kimura K, Okuyama M, Mori H, Kimura A and Chanchao C: *In vitro* antiproliferative/cytotoxic activity on cancer cell lines of a cardanol and a cardol enriched from Thai *Apis mellifera* propolis. *BMC Complement Altern Med* 12: 27, 2012.
- Kubina R, Kabała-Dzik A, Dziedzic A, Bielec B, Wojtyczka RD, Bułdak RJ, Wyszynska M, Stawiarska-Pięta B and Szaflarska-Stojko E: The ethanol extract of polish propolis exhibits anti-proliferative and/or pro-apoptotic effect on HCT 116 colon cancer

- and Me45 malignant melanoma cells *in vitro* conditions. *Adv Clin Exp Med* 24: 203-212, 2015.
- 18 Zhang J, Cao X, Ping S, Wang K, Shi J, Zhang C, Zheng H and Hu F: Comparisons of ethanol extracts of chinese propolis (poplar type) and poplar gums based on the antioxidant activities and molecular mechanism. *Evid Based Complement Alternat Med* 2015: 307594, 2015.
- 19 Bankova V, Popova M and Trusheva B: Propolis volatile compounds: chemical diversity and biological activity: a review. *Chem Cent J* 8: 28, 2014.
- 20 Machado BA, Barreto Gde A, Costa AS, Costa SS, Silva RP, da Silva DF, Brandão HN, da Rocha JL, Nunes SB, Umsza-Guez MA and Padilha FF: Determination of parameters for the supercritical extraction of antioxidant compounds from green propolis using carbon dioxide and ethanol as co-solvent. *PLoS One* 10: e0134489, 2015.
- 21 Machado BA, Silva RP, Barreto Gde A, Costa SS, Silva DF, Brandão HN, Rocha JL, Dellagostin OA, Henriques JA, Umsza-Guez MA and Padilha FF: Chemical composition and biological activity of extracts obtained by supercritical extraction and ethanolic extraction of brown, green and red propolis derived from different geographic regions in Brazil. *PLoS One* 11: e0145954, 2016.
- 22 Nakajima Y, Tsuruma K, Shimazawa M, Mishima S and Hara H: Comparison of bee products based on assays of antioxidant capacities. *BMC Complement Altern Med* 9: 4, 2009.
- 23 Machado JL, Assunção AK, da Silva MC, Dos Reis AS, Costa GC, Arruda Dde S, Rocha BA, Vaz MM, Paes AM, Guerra RN, Berretta AA and do Nascimento FR: Brazilian green propolis: anti-inflammatory property by an immunomodulatory activity. *Evid Based Complement Alternat Med* 2012: 157652, 2012.
- 24 Shimizu K, Ashida H, Matsuura Y and Kanazawa K: Antioxidative bioavailability of artemisinin C in Brazilian propolis. *Arch Biochem Biophys* 424: 181-188, 2004.
- 25 Szliszka E, Mertas A, Czuba ZP and Król W: Inhibition of inflammatory response by artemisinin C in activated RAW264.7 macrophages. *Evid Based Complement Alternat Med* 2013: 735176, 2013.
- 26 Xie XL, Gi M, Fujioka M, Doi K, Yamano S, Tachibana H, Fang H, Kakehashi A and Wanibuchi H: Ethanol-extracted propolis enhances BBN-initiated urinary bladder carcinogenesis *via* non-mutagenic mechanisms in rats. *Food Chem Toxicol* 83: 193-200, 2015.
- 27 Song YS, Jin C, Jung KJ and Park EH: Estrogenic effects of ethanol and ether extracts of propolis. *J Ethnopharmacol* 82: 89-95, 2002.
- 28 Watanabe MA, Amarante MK, Conti BJ and Sforcin JM: Cytotoxic constituents of propolis inducing anticancer effects: a review. *J Pharm Pharmacol* 63: 1378-1386, 2011.
- 29 Akao Y, Maruyama H, Matsumoto K, Ohguchi K, Nishizawa K, Sakamoto T, Araki Y, Mishima S and Nozawa Y: Cell growth inhibitory effect of cinnamic acid derivatives from propolis on human tumor cell lines. *Biol Pharm Bull* 26: 1057-1059, 2003.
- 30 Yasui Y, Miyamoto S, Kim M, Kohno H, Sugie S and Tanaka T: Aqueous and ethanolic extract fractions from the Brazilian propolis suppress azoxymethane-induced aberrant crypt foci in rats. *Oncol Rep* 20: 493-499, 2008.
- 31 de Lima RO, Bazo AP, Said RA, Sforcin JM, Bankova V, Darros BR and Salvadori DM: Modifying effect of propolis on dimethylhydrazine-induced DNA damage but not colonic aberrant crypt foci in rats. *Environ Mol Mutagen* 45: 8-16, 2005.
- 32 Kawabe M, Lin C, Kimoto N, Sano M, Hirose M and Shirai T: Modifying effects of propolis on MeIQx promotion of rat hepatocarcinogenesis and in a female rat two-stage carcinogenesis model after multiple carcinogen initiation. *Nutr Cancer* 37: 179-186, 2000.
- 33 Doi K, Wanibuchi H, Salim EI, Morimura K, Kinoshita A, Kudoh S, Hirata K, Yoshikawa J and Fukushima S: Lack of large intestinal carcinogenicity of 2-amino-1-methyl-6-phenylimidazo [4,5-b]pyridine at low doses in rats initiated with azoxymethane. *Int J Cancer* 115: 870-878, 2005.
- 34 Tomayko MM and Reynolds CP: Determination of subcutaneous tumor size in athymic (nude) mice. *Cancer Chemother Pharmacol* 24: 148-154, 1989.
- 35 Takemiya M, Miyayama H and Takeuchi T: Pathogenesis of 1,2-dimethylhydrazine-induced carcinomas in rat intestine. I. The induction of mucin producing carcinomas in rat intestine. *Acta Pathol Jpn* 32: 257-264, 1982.
- 36 Bird RP: Observation and quantification of aberrant crypts in the murine colon treated with a colon carcinogen: preliminary findings. *Cancer Lett* 37: 147-151, 1987.
- 37 Almeida EC and Menezes H: Anti-inflammatory activity of propolis extracts: a review. *J Venom Anim Toxins* 8: 191-212, 2002.
- 38 Kakehashi A, Ishii N, Fujioka M, Doi K, Gi M and Wanibuchi H: Ethanol-extracted Brazilian propolis exerts protective effects on tumorigenesis in Wistar Hannover rats. *PLoS One* 11: e0158654, 2016.
- 39 Alrawi SJ, Schiff M, Carroll RE, Dayton M, Gibbs JF, Kulavlat M, Tan D, Berman K, Stoler DL and Anderson GR: Aberrant crypt foci. *Anticancer Res* 26: 107-119, 2006.
- 40 Hayashi N, Tsutsumi M, Fukura M, Yano H, Tsuchishima M and Takase S: Effect of chronic dietary ethanol consumption on colonic cancer in rats induced by 1,1-dimethylhydrazine. *Alcohol Clin Exp Res* 31: S72-76, 2007.
- 41 Ryu CS, Oh SJ, Oh JM, Lee JY, Lee SY, Chae JW, Kwon KI and Kim SK: Inhibition of cytochrome P450 by propolis in human liver microsomes. *Toxicol Res* 32: 207-213, 2016.
- 42 Naramoto K, Kato M and Ichihara K: Effects of an ethanol extract of Brazilian green propolis on human cytochrome P450 enzyme activities *in vitro*. *J Agric Food Chem* 62: 11296-11302, 2014.
- 43 Reuter S, Gupta SC, Chaturvedi MM and Aggarwal BB: Oxidative stress, inflammation, and cancer: How are they linked? *Free Radic Biol Med* 49: 1603-1616, 2010.
- 44 Müller MF, Florian S, Pommer S, Osterhoff M, Esworthy RS, Chu FF, Brigelius-Flohé R and Kipp AP: Deletion of glutathione peroxidase-2 inhibits azoxymethane-induced colon cancer development. *PLoS One* 8: e72055, 2013.
- 45 Kumazaki M, Shinohara H, Taniguchi K, Yamada N, Ohta S, Ichihara K and Akao Y: Propolis cinnamic acid derivatives induce apoptosis through both extrinsic and intrinsic apoptosis signaling pathways and modulate of miRNA expression. *Phytomedicine* 21: 1070-1077, 2014.

Received December 3, 2016

Revised January 30, 2017

Accepted February 1, 2017